# Porphyrias – An Overview and Update for Physicians and their Staffs

#### Authors:

Brandon Marion, MD Jared Rejeski, MD Sean Rudnick, MD Herbert L. Bonkovsky, MD

#### Affiliation:

Section on Gastroenterology and Hepatology, Department of Internal Medicine,

Wake Forest University School of Medicine, Winston-Salem, NC, 27157

### **Email Addresses:**

<u>brmarion@wakehealth.edu</u> <u>jarejesk@wakehealth.edu</u> <u>srudnick@wakehealth.edu</u> hbonkovs@wakehealth.edu

### Address for Correspondence:

Herbert L. Bonkovsky, MD

NRC E-112, Wake Forest Baptist Medical Center, 1 Medical Center Blvd, Winston-Salem, NC, 27157

**Key words:** 5 [delta]aminolevulinic acid, 5aminolevulinic acid synthase, heme, hepatitis C, iron, photosensitivity, porphobilinogen, porphyria, porphyrins

#### Abstract

Heme is an essential molecule involved in various biochemical processes in many species. It is used in the formation of cytochromes P-450, mitochondrial cytochromes, hemoproteins, catalase, peroxidase, myoglobin, and hemoglobin. Formation of the heme molecule involves a multistep process using eight enzymes. Biosynthesis of heme occurs in the mitochondria and in the cytoplasm. Most tissues in the human body synthesize heme, but the main sites of formation are in the bone marrow (erythroblasts) and in the liver (hepatocytes). Porphyrias are a unique group of disorders mainly due to inborn errors of metabolism of the heme synthetic pathway. The deficient activity of the enzymes can lead to a build-up of heme precursors, resulting in wide heterogeneity of clinical symptoms. To date, there are nine described porphyrias: aminolevulinic acid dehydratase deficient porphyria (ALADP), acute intermittent porphyria (AIP), hereditary coproporphyria (HCP), variegate porphyria (VP), porphyria cutanea tarda (PCT), hepatoerythropoietic porphyria (HEP), congenital erythropoietic porphyria (CEP), erythropoietic protoporphyria (EPP), and X-linked protoporphyria (XLPP). The classification of porphyrias is based on 1) the main sites of heme precursor synthesis (hepatic, erythropoietic), 2) acute or chronic porphyria, and 3) cutaneous involvement. In this review, we focus on AIP, PCT, and EPP, the three most common forms of porphyria in the United States. A case vignette for each of the three is provided and followed by a discussion regarding the clinical features, diagnosis/management, and prognosis pathogenesis. of each. Management of AIP currently revolves around avoidance of drugs and chemicals and severe caloric deprivation, which may trigger acute attacks, and use of intravenous heme for acute attacks. Exciting new therapies, particularly siRNA to down regulate hepatic 5-aminolevulinic acid synthase, are under active development. Management of EPP currently involves protection from sunlight, but implants of afamelanotide have shown good efficacy and are already approved by the European Medicines Agency.

**Abbreviations used:** AFP – alpha-fetoprotein, AIP – acute intermittent porphyria, ALA – 5 [delta]-aminolevulinic acid, ALADP –

aminolevulinic acid dehydratase deficient porphyria, ALAS-1 – 5aminolevulinic acid synthase-1, CEP – congenital erythropoietic porphyria, CT – computed tomography, ePP – erythrocyte protoporphyrin, EPP – erythropoietic protoporphyria, GABA – gammaamino butyric acid, HCC – Hepato-cellular carcinoma, HCP – hereditary coproporphyria, HCV – hepatitis C virus, HEP – hepatoerythropoietic porphyria, HFE – the gene mutated in the common, HLA-linked form of hereditary hemochromatosis, HIV – human immunodeficiency virus, PBG – porphobilinogen, PBGD – porphobilinogen deaminase, PCT – porphyria cutanea tarda, PP – protoporphyrin, UROD - uroporphyrinogen decarboxylase, VP – variegate porphyria, XLPP – X-linked protoporphyria

## 1. Introduction: Overview of the **Porphyrias**

Defects within the eight step process of heme synthesis result in the disabling effects of porphyria (Figure 1). The symptoms associated with the porphyrias are wide-ranging and often result in broad evaluations before a diagnosis is considered and confirmed. There are two broad categories of classification for the eight porphyrias: hepatic or erythropoietic and acute or chronic (Table 1). Porphyria is a

disease that has been prevalent in both history books and folklore. It is believed that the first mention of porphyria was by Hippocrates in 460 BCE and some believe that King George III and Vincent van Gogh may have suffered from porphyria.<sup>[1-5]</sup> This review will focus on the three most common types of porphyria seen in the United States (US): acute intermittent porphyria (AIP), porphyria cutanea tarda (PCT), and erythropoietic protoporphyria (EPP).

	Acute Hepatic porphyrias	Chronic Hepatic porphyrias	Erythropoietic porphyrias
Types of	1. Aminolevulinic acid dehydratase	1. Porphyria cutanea tarda	1. Congenital
porphyria	deficient porphyria	2. Hepatoerythropoietic	erythropoietic porphyria
porphyria	2. Acute intermittent porphyria	2. Tiepatoerythropoletic porphyria	2. Erythropoietic
	3. Hereditary coproporphyria	porpriyria	protoporphyria
	4. Variegate porphyria		3. X-linked protoporphyria
	4. Vanegate porpriyria		3. A-miked protoporphyria
Gender	Female > male $[\sim 4>1]$	Male > female	
Frequency			
Site of origin	Liver	Liver	Bone marrow
Inheritance	Autosomal dominant – AIP, HCP,	Usually acquired.	Autosomal recessive – EPP
	VP	Autosomal recessive or co-	X-linked-XLPP
	ALADP - autosomal recessive	dominant	Autosomal recessive – CEP
Key clinical	Neurovisceral symptoms		CEP Cutaneous lesions on
features		Cutaneous lesions on sun	sun exposed areas (painless
	Photocutaneous disease in HCP, VP	exposed areas, especially	blisters, skin fragility,
		after minor mechanical	sclerodermatous changes,
		trauma (painless blisters,	hypertrichosis)
		skin fragility,	EPP, XLPP—Acute
		sclerodermatous changes,.	Burning, pain, pruritus,
		Cheeks and temples	swelling after sun exposure
		hypertrichosis	
Key	ALADP—Increased urinary ALA,	Increased urinary Uro and	CEP—increased urinary
biochemical	CP 3	heptacarboxyl- porphyrins,	uroporphyrin 1,
findings in	AIP, HCP, VP—Increased urinary	Increased stool	coproporphyrin 1,
active	ALA, PBG, uroporphyrin 1, CP 3	isocoproporphyrins	EPP, XLPP—Urine is
disease			normal unless hepatopathy
			has developed. Increased
			PP in plasma and RBCs
Abbreviations: AIP, Acute intermittent porphyria; ALA, 5-aminolevulinic acid; CEP, congenital erythropoietic			
	coproporphyrin; EPP, erythropoietic pr		• • •

# **Table 1. Main Schemes of Classification of the Porphyrias**

porphyria; CP, coproporphyrin; EPP, erythropoietic protoporphyria; HCP, hereditary coproporphyria; PBG, porphobilinogen; VP, variegate porphyria.

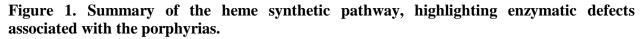

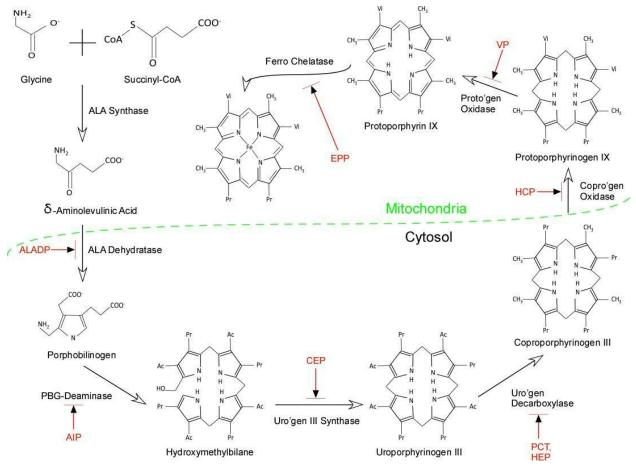

**Figure 1.** The heme synthetic pathway involves eight enzymes, four of which are active in the mitochondria, and four of which are active in the cytoplasm. The pathway is initiated and completed in the mitochondria. Intermediate steps in the cytoplasm begin with the activity of 5-aminolevulinic acid [ALA] dehydratase, also known as PBG synthase. Open arrows indicate progression through the pathway. Deficiency [indicated by blocked red arrows] in any of the eight enzymes involved in the pathway may contribute to development of acute or chronic hepatic porphyrias or erythropoietic porphyrias, as shown in red.

**Abbreviations:** Ac, acetate; AIP, acute intermittent porphyria; ALA, 5-aminolevulinic acid; ALADP, ALA dehydratase deficiency porphyria; CEP, congenital erythropoietic porphyria; copro'gen, coproporphyrinogen; EPP, erythropoietic protoporphyria; HCP, hereditary coproporphyria; HEP, hepatoreythropoietic porphyria; PBG, porphobilinogen; PCT, porphyria cutanea tarda; Pr, propionate; proto'gen, protoporphyrinogen; Uro'gen, uroporphyrinogen; Vi, vinyl; VP, variegate porphyria.

(Used with permission from Lane AM, McKay JT, Bonkovsky HL. Advances in the management of erythropoietic protoporphyria - role of afamelanotide. Appl Clin Genet. 2016; 9:179-189.)

# 2. The acute porphyrias – acute intermittent porphyria as the paradigm

# 2.1. Case Vignette

A 26-year-old woman, G0P0, with history of anxiety presented to the emergency room with severe, colicky lower abdominal pain that had been present in gradually ascending severity for the past 18 hours. Her abdominal pain, as before, was gradual in onset and did not improve with counter acetaminophen over the or naproxen. In addition to her abdominal pain, she also had noted fatigue, weakness, and difficulty with concentration for several days. She previously had presented twice to a local emergency room with similar symptoms over the past six months.

On review, she has been actively attempting to lose weight. She has been on a vigorous exercise and weight loss regimen over the past 5 months. She has not been prescribed any new medications. Currently, she is taking an oral contraceptive, which she has been taking for 3 years. She has a surgical history of an appendectomy 8 years ago. She has also been recently referred to her local general surgeon for consideration of a cholecystectomy because of her recurrent abdominal pain. She notes that, during episodes of recurrent pain, she develops nausea, anorexia, darkening of urine color and constipation.

In the emergency room, height was 67 inches; weight 175 lbs, BMI 27.4 kg/m<sup>2</sup>; temperature was 98.6 F, blood pressure 152/84 mmHg, heart rate 107 beats/min, respiratory rate 18 breaths/min. She was oriented but lethargic and slow to respond to questions. The cardiopulmonary exam was normal. The abdomen was soft. nondistended, and nontender to palpation with hypoactive bowel sounds. Α neurological exam revealed no focal deficits.

The laboratory evaluation revealed hyponatremia, with serum sodium = 128 mEq/L. Her remaining laboratory evaluation

was normal including liver function tests, serum lipase and amylase, and a serum Helicobacter pylori antibody. In addition, a contrast-enhanced computed tomography (CT) scan of the abdomen and pelvis was obtained and normal, as had three previous CT scans.

After receiving intravenous fluids and analgesics, she had improvement in her symptoms. Just prior to her discharge, she was witnessed by the emergency room staff to have a grand-mal seizure, and she was administered intravenous lorazepam.

She was admitted for additional Given observation. her young age, abdominal pain, hyponatremia, and seizure, a spot urinary porphobilinogen (PBG) and 5-[delta]-aminolevulinic acid (ALA) were checked and were found to be markedly elevated. Acute intermittent porphyria was suspected at this point. A 24-hour urine PBG was significantly elevated at 111 mg/d (reference range 0-4). She was administered intravenous hematin at 4 mg/kg/d for 4 days with improvement in her symptoms and was discharged in stable condition.

# 2.2. Clinical Features

The term "acute porphyria" was first coined by the Swedish internist Jan Waldenström to describe Swedish patients who had episodic neurologic crises.<sup>[6]</sup> The porphyrias can present acute with nonspecific symptoms. Patients who experience symptoms due to acute intermittent porphyria are often misdiagnosed and dismissed as having functional or psychosomatic pain. Some patients are also labeled as drug seekers given recurrent presentations for pain without satisfactory response to а analgesics.<sup>[7]</sup>

The acute hepatic porphyrias include aminolevulinic acid dehydratase deficient porphyria (ALADP), acute intermittent porphyria (AIP), hereditary coproporphyria (HCP), and variegate porphyria (VP). The clinical characteristics of an acute porphyric attack are similar for each of the acute porphyrias, but are typically more severe in AIP.<sup>[8]</sup> It is thought that the buildup of heme precursors, especially of ALA, has effects on the nervous system, which causes most of the clinical symptoms. The acute attack, as in the foregoing clinical vignette, typically is characterized by severe abdominal pain, neurovisceral disturbances, and circulatory disturbances.<sup>[9]</sup>

Except for the very rare autosomal recessive ALADP form, it is atypical for persons with acute porphyrias to experience symptoms before the onset of puberty. Acute attacks are more common and severe in women than in men (ratio  $\sim$  4:1). Acute attacks occur in women with peak incidence in the third and fourth decades of life.<sup>[9,10]</sup> It is less likely for women to experience acute attacks before menarche or after menopause. Medications. especially inducers of cytochromes P-450 and hepatic ALA and suicide substrates synthase, of cytochromes P-450, are major triggering or exacerbating factors. Others include progesterone and related chemicals, oral contraceptives, caloric deprivation, fasting, severe illness, and crash diets.<sup>[9,11,12]</sup>

Abdominal pain is regarded as a hallmark of an acute porphyric attack as it occurs in 85-90% of patients with AIP.<sup>[13,14]</sup> It is thought to be due to autonomic nervous system dysfunction. Patients can also have symptoms of nausea, vomiting, and constipation with abdominal imaging revealing a paralytic ileus.<sup>[9]</sup> Bowel sounds are often found to be decreased or absent on physical diaphoresis. exam. Fever. systemic tachycardia, and arterial hypertension, yet also with orthostatic hypotension, may also be present. These are evidence of sympathetic nervous system hyperactivity.

The acute porphyrias also exhibit effects on the central and peripheral nervous

system. Peripheral neuropathy is a mostly motor neuron process due to axonal degeneration.<sup>[15]</sup> Patients who have frequent develop chronic acute attacks can neuropathic pain.<sup>[16]</sup> Patients can even develop respiratory failure and quadriparesis. When the central nervous system is involved, patients can present with irritability, insomnia, anxiety, paranoia, hallucinations, and psychoses.<sup>[9]</sup> Major motor seizures occur in up to 20% of acute attacks.<sup>[17]</sup> Treatment porphyric with anticonvulsants can be challenging as many of the commonly used anti-convulsants (barbiturates, hydantoins, valproate, etc) can precipitate and/or worsen acute porphyric attacks.

addition psychiatric In to the symptoms. schizophrenia and bipolar disorder have been associated with AIP. Waldenström observed that schizophrenia was common in families of patients with AIP.<sup>[31]</sup> In 1993, Sanders et al described an association between genetic variations of the porphobilinogen deaminase gene and schizophrenia.<sup>[32]</sup> Several studies after this have not been able to reproduce these findings however. Results from a Swedish study showed that individuals with AIP had a fourfold excess risk of being diagnosed with schizophrenia or bipolar disorder.<sup>[33]</sup> This study also showed an increased risk of schizophrenia and bipolar disorder in first degree relatives of individuals with AIP.

# 2.3. Pathogenesis

Porphyrias are caused by defects in genes of heme biosynthesis (Figure 1). These genetic disorders lead to high accumulations and toxic buildup of porphyrins and their precursors, ALA and PBG, which, respectively, can cause dermatologic and neurovisceral symptoms. These inborn errors of metabolism can lead to hepatic overproduction of the porphyrin precursors, ALA and PBG.

As already described, medications, fasting. and progesterone among are precipitating factors the acute of porphyrias.<sup>[18,19]</sup> There has been much interest regarding the pathogenesis of symptoms due to porphyria. Bonkovsky and Schady others postulated and two hypotheses regarding this: 1) cellular heme deficiency causing a significant reduction in heme-proteins in neuronal cells and 2) ALA being neurotoxic at the levels seen during an acute porphyria attack.<sup>[29]</sup> The causative factors are thought to increase the demand for hepatic heme. The decreased hepatic heme induces the synthesis of the housekeeping form of 5-aminolevulinic acid synthase (ALAS-1). This enzyme is known as the gateway for the biosynthesis of heme as it is not only the first enzyme in the pathway, but it is also normally the ratelimiting step in synthesis.

In AIP, the major metabolic defect is decreased activity (usually about 50% of normal) of hepatic PBG deaminase (PBGD), also known as hydroxymethyl bilane synthase. The inheritance is usually autosomal dominant, albeit with low clinical penetrance, due to several gene mutations.<sup>[9]</sup> PBGD is the third enzyme in the heme pathway, following ALA synthase and then dehydratase (Figure ALA 1). When precipitating factors are avoided, the reduced enzyme activity of PBGD adequately

supplies hepatic heme to maintain normal functional status. When cytochrome P-450 enzymes are induced by certain medications or chemicals, the demand for heme is increased. This, in turn, leads to depression of hepatic ALAS-1 and to uncontrolled overproduction of ALA and, except for ALADP, also PBG. Additionally, it has been observed that certain medications/drugs can also directly activate ALAS-1. This ultimately results in a buildup of the heme precursors ALA and PBG due to the deficiency of PBGD.

ALA, PBG, and other hepatic heme precursors are thought to be able to cross the blood brain barrier.<sup>[9]</sup> Once this occurs, the heme precursors exert their neurotoxic effects throughout the brain. ALA is also structurally similar to gamma-amino butyric acid (GABA). Thus, it is believed that ALA has neurotoxic effects in the brain and also has the potential to bind to GABA receptors. Neurological symptoms such as mental status change and seizures are felt to be secondary to this mechanism. In all acute porphyrias, there are elevations in plasma and urine ALA levels, which reinforces the notion that it is a major pathogenic factor.

## 2.4. Management

See Table 2.

	Recommendations
Dietary/Lifestyle modifications	<ul> <li>Avoidance of prolonged fasting states, crash diets</li> <li>Avoidance of alcohol or minimal use</li> </ul>
	<ul> <li>Diet balanced in carbohydrates (30-40 kcal/kg IBW/d) and protein (1-1.5 g/kg IBW/d)</li> <li>Minimize excessive emotional stress, physical exertion</li> <li>Identify precipitating agents and avoid known triggers</li> </ul>
Laboratory evaluation	<ul> <li>Urinary ALA, PBG, porphyrins (markedly elevated during an acute attack) – spot urine sample [26]</li> <li>Plasma and fecal porphyrins</li> </ul>

# Table 2. Summary of Management of the Acute Porphyrias

	<ul> <li>Erythrocyte PBG deaminase level</li> <li>Genetic testing/gene sequencing (if positive biochemical evaluation)</li> <li>Monitor iron/ferritin levels</li> <li>Electrolytes, renal/hepatic function</li> </ul>	
Acute porphyria attacks	<ul> <li>Goal is to reduce hepatic ALAS-1 activity</li> <li>&gt; 300 g carbohydrate per day (enterally or parenterally)</li> <li>Intravenous hydration with 10% glucose solution daily</li> <li>Analgesics: acetaminophen, meperidine, morphine</li> <li>Intravenous heme 3-5 mg/kg daily for 3-5 days</li> <li>Propranolol or nadolol (sympathetic hyperactivity)</li> <li>Monitor urinary ALA, PBG</li> </ul>	
Hepatocellular carcinoma screening	<ul> <li>Age &gt; 50</li> <li>Abdominal ultrasound (or alternative form of imaging) every 6-12 months</li> <li>Serum AFP every 6-12 months</li> </ul>	
Special considerations - Cyclical attacks associated with menstruation - Seizures	<ul> <li>GnRH analogue, e.g., Leuprolide</li> <li>Low dose oral contraceptives</li> <li>Clonazepam, magnesium, gabapentin, levetiracetam have been shown to be tolerated</li> </ul>	
Frequent or refractory acute attacks	- Consider referral for liver transplantation	
AFP – alpha-fetoprotein, ALA – 5- [delta]-aminolevulinic acid, g/kg – grams per kilogram, IBW/d – ideal body weight per day, mg/kg – milligrams per kilogram, PBG – porphobilinogen, ALAS-1 - 5-aminolevulinic acid synthase-1		

## 2.1. Prognosis

Acute porphyric attacks can last days to weeks. When managed adequately, symptoms typically improve in three to five days. During the interim between acute attacks, patients are mostly asymptomatic. Recurrent attacks can result in neuropathy and neurological deficits like wrist and foot drop.<sup>[16]</sup> However, motor symptoms are not always permanent and can resolve slowly over a period of months to years.

Studies of individuals with longstanding disease have revealed an increased prevalence of chronic kidney and liver disease.<sup>[20,21]</sup> The development of kidney disease has been found to be secondary to chronic tubulointerstitial nephropathy and focal cortical atrophy.<sup>[12,21]</sup> There have also been studies that suggest chronic kidney disease may be due to porphyria-associated nephropathy. This nephropathy is believed to be more likely to occur in patients who harbor a hypomorphic genetic variant in the human peptide transporter 2, which is a transporter of ALA.<sup>[22,23]</sup> The hypothesis is that more nephrotoxic ALA accumulates in those with the hypomorphic allele.

Patients with biochemically active acute hepatic porphyria are also at increased risk of developing hepatic fibrosis, which may progress to develop cirrhosis.<sup>[24]</sup> It is established that this cohort is at an increased risk of developing hepatocellular carcinoma with a higher incidence between the ages of 50-60 years old.<sup>[25,26]</sup> Screening for hepatocellular carcinoma (HCC) with abdominal imaging and serum alpha-fetoprotein (AFP) levels are recommended in individuals age 50 or older, especially in those with frequent attacks or long standing biochemically active disease.

Novel therapies for acute porphyria are currently being developed. Gene therapy is one such alternative therapy. Currently, a method for delivering PBGD to hepatocytes via a viral vector is being studied. At this time, this approach has not shown significant improvement in ALA or PBG levels.<sup>[27]</sup> Investigation of the use of small interfering RNA (siRNA) directed against ALAS-1 is also underway. Givosiran (Alnylam Pharmaceuticals, Cambridge, MA) is a siRNA designed to target hepatic ALAS-1, which would lead to a reduction in ALA synthesis.<sup>[28]</sup> Preliminary studies have shown decreased expression of ALAS-1 after a single subcutaneous injection.<sup>[29]</sup> Individuals with severe, refractory, or recurrent attacks, despite optimal management, should be considered for orthotopic liver transplantation as this has been curative.<sup>[30]</sup>

The quality of life in any disease state is important to assess. A small study in Spain evaluated anthropometric and qualityof-life parameters in patients with AIP and showed statistically significant differences in certain anthropometric measures and in the quality of life assessed by the EuroQol-5D compared to controls.<sup>[35]</sup> These tools have the potential to be included in the armamentarium of clinicians to help guide care for patients with acute intermittent porphyria.

The greatest challenge currently still remains in making a diagnosis of acute hepatic porphyria in patients presenting with diverse features of acute attacks. Once established, prevention of future acute attacks is key and much effort continues at raising the awareness of diagnostic evaluation and management of the acute hepatic porphyrias.

# 3. Porphyria cutanea tarda

# 3.1. Case Vignette

A 57-year-old male with a family history including hemochromatosis and cirrhosis in his father presented for evaluation of blisters and vesicles on his hands. He had seen several local physicians who were unable to identify the etiology of his skin lesions. The patient reported approximately 1/2pack smoking of cigarettes per day for approximately 20 years, and consuming up to a case of beer per day for approximately 15 years. He also formerly used intravenous drugs and intranasal cocaine. Physical exam was notable for scattered blisters, vesicles, and sores on the hands, and scalp. Some of the areas had a crusted appearance, but there were no signs of secondary infection. The liver edge was firm and palpable under the right costal margin. Complete blood count was within normal limits. Liver chemistries showed mildly elevated serum aminotransferase levels (AST 40, ALT 71) with normal total bilirubin and alkaline phosphatase. Serum ferritin was elevated at 516 ng/mL, and transferrin saturation was increased at 55%. A random spot urine revealed markedly increased urinary total porphyrins (2,250 mcg/g creatinine), with predominance of 8- and 7- [uro- and heptacarboxyl-] porphyrins. Plasma porphyrin was increased at 5 mcg/dL, also predominantly uro- and heptacarboxyl porphyrins, and the peak of fluorescence emission was at 620 nm. These findings established the diagnosis of PCT. Activity uroporphyrinogen decarboxylase in of erythrocytes was normal, and genetic testing of the uroporphyrinogen decarboxylase (UROD) gene revealed no mutations, indicating that the man had sporadic, acquired, type I PCT. Hepatitis C virus (HCV) antibody was positive, and infection was confirmed with positive HCV RNA followed by HCV genotyping (1a). Genetic testing for hemochromatosis (HFE) was notable for compound heterozygosity for C282Y (major) and H63D (minor) Fibroscan mutations. showed median stiffness of 8 kPa corresponding to a Metavir fibrosis score of F2/4. Liver biopsy confirmed F2 disease, and showed moderate (2/4) iron staining, predominantly in periportal hepatocytes. The patient was strongly advised to discontinue alcohol consumption and tobacco use. Therapeutic phlebotomy was initiated weekly until serum ferritin had dropped to goal range (25-75 ng/mL), at which time HCV therapy with sofosbuvir/ledipasvir was initiated with regression of skin lesions and cure of HCV infection. PCT did not recur during 2 years of follow-up after these therapies.

# **3.2. Clinical Features**

PCT, one of the chronic hepatic porphyrias is clinically characterized first and foremost by vesicles, bullae, blisters, and sores in sun exposed areas, most notably the hands. This does not represent acute photosensitivity, as is seen in EPP/X-linked protoporphyria (XLPP), but rather results from mild trauma to sun exposed areas, including forehead, ears, and neck. In contrast to acute porphyrias, there are no acute neurovisceral attacks, and the cutaneous manifestations are insidious in onset. With chronic and repeated trauma and ongoing sun exposure, chronic thickening of the skin with sclerodermatouslike changes may develop, as may small whitish papules, called 'milia.'

In most countries and regions, PCT is the most common type of porphyria in humans.<sup>[36]</sup> It is associated with iron loading in the liver and additional tissues. Iron overload is often related to a mutation in the hereditary hemochromatosis genes (typically Additional associations include HFE). excess alcohol use (alcohol-related liver disease), and cigarette use. Infections with chronic HCV or human immunodeficiency virus (HIV) are also associated with PCT. Hepatic involvement is characterized by aminotransferase elevated levels in conjunction with elevated iron indices.<sup>[37]</sup> Markers of hepatic synthetic function are generally normal at presentation.

# 3.3. Pathogenesis

The primary metabolic defect driving PCT is a deficiency in the activity of liver UROD. This enzyme's role is to convert uroporphyrinogen to coproporphyrinogen (Figure 1), which then goes on to form heme. Inhibition of this enzyme, whether through acquired deficiency of activity, or hereditary partial deficiency, in the presence of other risk factors, may result in accumulation of uro- and heptacarboxylporphyrins within hepatocytes. The major additional factors which diminish the of include activity UROD alcohol excess/alcohol-related liver disease. exposure to estrogens, chronic infection with HCV or HIV, and iron overload (usually related to *HFE* mutations).<sup>[38-45]</sup> Α combination of these pathogenic factors is believed to induce oxidative stress within the liver leading to oxidation of uro- and heptacarboxyl-porphyrinogens to their corresponding porphyrins which are not substrates for UROD (Figure 2).

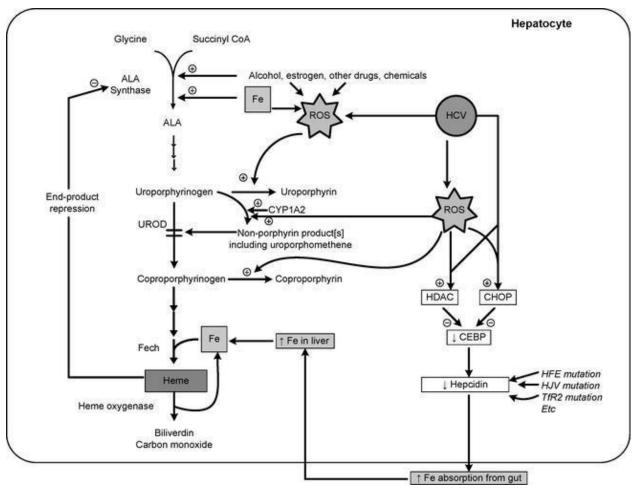

Figure 2. The molecular pathogenesis of porphyria cutanea tarda.

**Figure 2.** The central roles of increased reactive oxygen species, iron, and HCV infection are highlighted. (From Caballes FR et al. Liv Intl 2012; 32: 880-93, used with permission of the authors and publisher.)

#### 3.4. Diagnosis and Management

Observation of the classic cutaneous manifestations as described above in conjunction with associated risk factors, should raise suspicion for PCT, and prompt further evaluation. The key diagnostic feature, is a marked increase in urinary porphyrins, with predominance of uro- and heptacarboxyl- porphyrins. A mild increase in urinary ALA and stool uroporphyrin and isocoproporphyrins can also be observed. Urinary PBG is normal.<sup>[46,47]</sup>

Treatment of PCT involves avoidance of sunlight and use of appropriate sunscreens and protection of sun-exposed skin to minor trauma. Additional interventions are aimed at modifiable risk factors, such as avoidance of alcohol, cigarettes, and estrogens. Treatment of underlying infectious precipitants such as HCV and HIV should be pursued.

In the presence of iron overload, therapeutic phlebotomy should commence with an initial goal of serum ferritin of 25 - 75 ng/mL. The use of low doses of antimalarial drugs (chloroquine or hydroxychloroquine, 100 mg initially twice or three times per week, with gradual increase to daily dosing over the first month) can be utilized to increase removal of porphyrins from hepatocytes (Table 3).<sup>[48]</sup> Remission of symptoms may take as long as six to nine months on therapy.

Table 5. Summary of Management of FC1		
	Management/treatment	Monitoring / Comments
Behavioral	<ul> <li>Avoid sunlight</li> <li>Utilize appropriate sunscreen / clothing</li> <li>Alcohol and tobacco cessation</li> </ul>	Most commercial sunscreen products of little or no value because they do not block long UV- blue light [Soret band]. Opaque zinc or titanium oxide pastes are effective. Protect especially the hands and forearms, face, neck
Dietary	<ul><li>Avoid excess iron including:</li><li>Supplements</li><li>Red meats</li></ul>	
Iron removal	<ul> <li>Therapeutic phlebotomy</li> <li>Weekly or Biweekly (~500 mL/session)</li> <li>Avoid anemia (no phlebotomy if Hgb &lt; 11 g/dL or Hct &lt; 33%)</li> <li>Chelation therapy</li> <li>Deferasirox (10 mg/Kg/day)</li> <li>Adverse effects: rash, hepatic/renal toxicity</li> </ul>	Target ferritin (marker of total body iron) 25-75 ng/mL Particularly indicated in subjects with hemochromatosis. Volume of blood removed may be modified if necessary—for example small subjects may have only ~300 mL blood removed/ session. Chelation therapy more expensive and with more frequent adverse effects, but may be indicated in those with anemia, such as in setting of ESRD.
Antimalarials * As an adjunct to iron removal	<ul> <li>-Chloroquine (125 mg twice/week)</li> <li>Can be used as monotherapy if anemic</li> <li>-Hydroxychloroquine (200 mg twice/week)</li> </ul>	Risk of relapse likely higher than after iron reduction therapy
Antiviral	<ul> <li>Hepatitis C therapy</li> <li>Genotype - dependent</li> <li>Current DAA regimens are well- tolerated</li> </ul>	HCV RNA levels Follow recommended guidelines of AASLD/IDSA
ESRD, end-stage		of Liver Diseases; DAA, direct acting antivirals; is C; Hgb, hemoglobin; Hct, hematocrit; IDSA,

Table 3.	<b>Summary</b>	of Management	of PCT
1 4010 01	S annual y	or management	

## 3.5. Prognosis

Although the long-term prognosis is generally favorable for patients with PCT who are treated, the severity of underlying liver ultimately drives prognosis. The prevalence of HCV and or alcohol-related liver injury in conjunction with the hepatic injury from PCT may result in advanced fibrosis or cirrhosis in these patients. Generally, liver transplant may be needed in these patients secondary to alcohol or HCVrelated liver disease. These patients are at increased risk for HCC, and should be screened with abdominal ultrasound and AFP every six months. Screening for varices should be pursued as clinically appropriate.

## **3.6.** Hepatoerythropoietic Porphyria (HEP)---Severe Homozygous/Compound Heterozygous Form of PCT

HEP is an uncommon inherited cutaneous porphyria which results from severe deficiency of UROD, usually due to compound heterozygous defects, or, rarely, a defect.<sup>[49,50]</sup> homozygous Notably. the enzyme defect occurs in all cells and tissues. This condition is rare, and typically presents in infancy with severe photosensitivity with the formation of blisters and vesicles, closely resembling the cutaneous findings of congenital erythropoietic porphyria (CEP) in children or PCT in adults. Management is difficult and vields less definitive results compared to other porphyrias. Avoidance of sunlight, protection of the skin, and prompt management of infectious complications is paramount. Data supporting the use of iron removal and antimalarial drugs have been disappointing.

Liver transplantation can be utilized for treatment, as the overproduction of porphyrins occurs predominately in the liver. However, because the defect is present in all cells, overproduction of porphyrins may persist after liver transplant, and bone marrow transplant may also be needed for definitive management.<sup>[51]</sup>

# 4. Erythropoietic Protoporphyria and X-linked Protoporphyria

## 4.1. Case Vignette

21-year-old Caucasian А man presented with a rash and abnormalities on screening tests from a community health fair. The patient stated he had had a "sun allergy" his "entire life" with development of burning, tingling, and pain after even very short periods of exposure (~15 minutes). He had seen multiple pediatric specialists without a definitive diagnosis. He endorsed a history of depressed affect as a result of avoiding sunlight and had undergone a cholecystectomy at age 20 (also had undergone liver biopsy during that operation), but otherwise stated he had been well. He was afebrile with unremarkable vital signs and brought recent lab results that showed a cholestatic liver injury with serum phosphatase 220 IU/L, alkaline total bilirubin 2.2 mg/dL, AST 49 IU/L, and ALT 51 IU/L. He also had a mild hypochromic, microcytic anemia with blood hemoglobin 10.8 g/dL and an MCV of 77 FL and hypovitaminosis D with a level of 19 ng/mL (ref range 30-100). Upon review of his prior evaluation, his liver biopsy showed crystal depositions which were birefringent on polarized microscopy with a Maltese cross pattern, sparse biliary canaliculi plugging with brown pigment, as well as early bridging fibrosis; his gallbladder contained pigmented stones. He had undergone urinary porphyrin studies, which were normal, shortly after his cholecystectomy. Physical examination revealed pale skin with hyperkeratotic patches on his knuckles, nose, and perioral area, but was otherwise normal. Labs from his current visit showed markedly elevated erythrocyte protoporphyrin levels (2150 mcg/dL, ref range 20-80), with 5% being zinc protoporphyrin and 95% metalfree protoporphyrin. Plasma porphyrin was also increased, 18 mcg/dL (ref range 0-1.0), and with fluorescence emission peak at 634 nm, following excitation by the Soret band of blue light (410 nm peak for excitation). Based upon these results, as well as the history and physical examination, a diagnosis of classical EPP was made. Gene mutation analysis of the *FECH* gene revealed a nonsense mutation on one allele (p C411X) and the low-expressing common alteration on the other allele (IVS3-48 T>C), confirming classical erythropoietic protoporphyria due to deficient activity of FECH.

# 4.2. Clinical Features

The prodrome and subsequent dermatologic changes associated with EPP present a unique challenge in diagnosis, as the phenotype varies widely and may mimic more common presentations such as contact dermatitis, solar urticaria, drug eruptions, and other cutaneous porphyrias.<sup>[9]</sup>

Stereotypical presentation of EPP involves a painful reaction to even brief exposure to sunlight. The average age of onset is four years-old based on data from the largest cohort available, and symptoms can begin after fewer than ten minutes of sun exposure – the majority of patients have symptoms within 30 minutes.<sup>[52]</sup> The duration to onset of symptoms has been shown to be directly related to the levels of erythrocyte protoporphyrin (ePP), with higher levels portending a lower tolerance to light exposure.<sup>[52]</sup> Typically patients develop "burning" (91%), "tingling" (78%), and "itching" (78%) with light exposure which, with continuing light exposure, progresses to erythematous, edematous, and occasionally petechial lesions on the exposed skin that may last for hours to days and are typically refractory to even highpotency analgesia.<sup>[52]</sup> Of importance, and in notable contrast to other forms of cutaneous porphyria, such as PCT, HEP, CEP, or VP, vesicles and blisters are distinctly uncommon and only occur with extended exposure to sunlight.<sup>[9]</sup> As EPP is a chronic cutaneous porphyria, hyperkeratosis and

lichenification may develop, as was noted with the patient in the above clinical vignette, and these lesions principally affect the knuckles and face in either a malar or perioral distribution.<sup>[9,52]</sup>

There are common coexisting clinical findings in patients afflicted with EPP such as iron deficiency anemia, hypovitaminosis D, decreased quality of life, pigment gallstones, and liver dysfunction varying from mild elevations in liver enzymes to fulminant hepatic failure.<sup>[53-55]</sup> Iron deficiency anemia is seen in approximately half of patients with EPP, and some circumstantial evidence suggests that symptoms may improve with iron repletion, although the opposite effect also has been described.<sup>[52, 56-59]</sup> Gallstones are seen in approximately a quarter of patients, and EPP should be suspected in all patients with pigment gallstones, especially in those without evidence of hemolysis. Decreased quality of life and vitamin D deficiency stem from the necessity of avoiding sunlight. Liver disease, as will be discussed in detail, varies in its severity, though typically presents as a cholestatic liver injury due to intracellular and canalicular crystal deposition. Of note, liver disease, as with other clinical manifestations of EPP, becomes more prevalent with higher ePP levels.<sup>[52]</sup>

# 4.3. Pathogenesis

Classical EPP stems from a genetic defect which affects the inner mitochondrial enzyme, ferrochelatase (or FECH).<sup>[60]</sup> When deficient, as in EPP, FECH is reduced in its ability to convert protoporphyrin (PP) into heme.<sup>[9]</sup> The final step in heme biosynthesis, namely insertion of Fe<sup>+2</sup> into PP, performed by ferrochelatase converts the fluorescent PP molecule into non-fluorescent heme (Figure 1).<sup>[9]</sup> In patients afflicted with EPP, FECH activity is markedly reduced to approximately 10-30% of normal controls; thus the end-product of decreased FECH activity is accumulation of PP.<sup>[9,54]</sup> PP is a strongly lipophilic molecule which allows for it to pass from erythrocytes to plasma and subcutaneous tissues.<sup>[62]</sup> As opposed to porphyria cutanea tarda and congenital erythropoietic porphyria where reactive species are in circulation, in EPP, PP is deposited into the skin because of the lipophilic properties.<sup>[52]</sup> The aforementioned fluorescent properties of PP become clinically evident after exposure to light, specifically blue light within the Soret band region (380-420nm), which results in excitation of the PP molecule into a high energy triplet state.<sup>[62]</sup> As these higher energy molecules return to lower energy states, they give rise to oxygen-containing free radicals that damage the tissues and vasculature where PP has deposited. It should be noted that blue light passes through windows and is produced by highintensity light bulbs, namely, those used in medical and dental procedures. Because PP is strongly lipophilic, any circulating PP is cleared from the circulation only by uptake into hepatocytes and subsequent secretion into the bile. Thus, the urine is clear of PP and testing for urinary porphyrins is ineffective for diagnosis of EPP or XLPP.

Genetic mechanisms of EPP have been elucidated and originate from mutations of the FECH gene, which is located on chromosome 18q21.3.<sup>[61]</sup> A majority of EPP cases are the result of a FECH mutation [missense, nonsense, frame shift, or deletion] on one allele in trans with the common hypomorphic variation in intron 3 (IVS3-48 T>C) on the other allele, as in the case presented above. Much less common, but still important entities within the genetic underpinnings of EPP are a FECH mutation on both alleles and an acquired form of the FECH mutation, typically from a myeloid disorder.

More recent data have unveiled a closely related phenotype with similar accumulation of PP, namely, XLPP, in

which the FECH gene is unaffected but rather in which there is a gain-in-function mutation (usually a deletion near the Cterminal) of the 5-aminolevulinate synthase-2 (ALAS2) gene, which is located on the X chromosome, hence the name X-linked PP.<sup>[7,63]</sup> About 5-10% of patients with the protoporphyric phenotype have XLPP.<sup>[64-66]</sup> The levels of zinc PP in erythrocytes are decidedly higher in XLPP, helping distinguish the two entities on diagnostic testing. Subjects with XLPP tend to have higher levels of ePP, more severe clinical disease, and higher risks of development of PP hepatopathy.

# 4.4. Diagnosis and Management

Diagnosis of EPP/XLPP requires documentation of elevated ePP levels. The screening test is total blood porphyrin with reflex testing of metal-free PP and zinc PP. If total blood porphyrins are elevated, and metal-free PP is >90%, then sequencing of the *FECH* gene will usually confirm EPP. If total blood porphyrins are elevated but the metal-free PP is 50-85% (with the remainder being zinc PP), exon 11 of the *ALAS2* gene should be sequenced as this likely represents XLPP. Most of the gain-of-function mutations in *ALAS2* are deletions of exon 11, which is a mutational 'hotspot.'

The mainstay of an effective EPP treatment regimen, at this juncture, is avoidance of blue light. Importantly, transparent sunscreens block only ultraviolet light and are ineffective in protecting EPP patients from the damaging effects of blue light.<sup>[9]</sup> Occasionally, and typically in those with darker complexions, light tanning can help extend the symptom-free interval with exposure to sunlight.<sup>[67]</sup> Because of the prevalence of gallstones and liver injury due to crystallization of the PP during its excretion in bile, surveillance for gallstones is warranted on an annual basis and liver function testing is warranted on a semiannual basis.<sup>[68]</sup> Of note, rising ePP levels may be a harbinger of liver disease and be monitored more closely, should concomitantly with liver function tests.<sup>[52]</sup> Given the risk of liver dysfunction due to high PP levels, hepatotoxins should be avoided and vaccination against viral hepatitis A and B should also be performed. Anything that causes cholestasis is likely to make EPP/XLPP markedly worse. The commonality of anemia and hypovitaminosis D implies that patients should be screened

for these issues and iron and vitamin D supplementation provided as necessary. Various other modalities of treatment have been suggested, though convincing data for their use are limited. These include high dose cimetidine, activated charcoal, colestipol, beta-carotene, plasmapheresis, red blood cell exchange transfusion, and intravenous heme.<sup>[68-74]</sup> Table 4 provides a summary of principles of management of EPP and XLPP.

	Management/treatment	Monitoring / Comments
Behavioral	<ul> <li>Avoid sunlight</li> <li>Utilize appropriate sunscreen / clothing</li> <li>Alcohol and tobacco cessation</li> <li>Light tanning</li> </ul>	Most commercial sunscreen products of little or no value because they do not block long UV- blue light (Soret band). Opaque zinc or titanium oxide pastes are effective. Tanning is generally recommended in those with darker complexions.
Laboratory and diagnostics	<ul> <li>Annual or semi- annual liver function testing</li> <li>Annual surveillance for gallstones</li> </ul>	ePP levels should be monitored concomitantly with liver testing.
Vaccination and supplements	<ul> <li>Ensure vaccination against hepatitis A and B</li> <li>Replete vitamin D and iron as necessary</li> </ul>	Iron deficiency and vitamin D are common but routine screening intervals have not been well defined.
Medications	• Afamelanotide 16mg subcutaneous injection every 60 days	Afamelanotide is pending US FDA approval. Numerous additional therapies have been proposed with minimal or conflicting evidence.
ePP, erythrocytic Administration.	protoporphyria; mg, milligra	m; US FDA, United States Food and Drug

Progressive liver dysfunction may ultimately necessitate orthotopic liver transplantation; however, the underlying physiology of liver dysfunction remains and thus, bone marrow transplantation (which, if successful, is curative) is occasionally considered for this reason.<sup>[75,76]</sup> The severity of EPP/XLPP is generally less in patients with greater natural skin pigmentation, such as in African-Americans, compared to fair-complexioned Caucasians. Patients with greater innate skin pigmentation may be able to gradually increase their endogenous eumelanin by

graded doses of sunlight in the spring. Drugs that stimulate eumelanin production show promise as therapy. One such drug, afamelanotide, has been approved for restricted use in Europe by the EMA. Pending United States Food and Drug Administration approval, afamelanotide may become an option for EPP/XLPP patients also in the United States, as it has been shown to reliably increase the symptom-free time during light exposure and improve quality of life.<sup>[77-79]</sup> Afamelanotide is a  $\alpha$ -melanocyte-stimulating congener of works hormone, which to increase production of eumelanin.<sup>[67]</sup> Afamelanotide increases eumelanin without the need for sunlight exposure; this well-tolerated therapy helps block the harmful effects of blue light while also reducing cytokine production, which helps reduce inflammation. [67,78,79]

# 4.5. Prognosis

EPP/XLPP is a chronic disease, and, if managed appropriately, serious complications can usually be avoided. Still, significant limitations in quality of life remain for affected individuals. Severity of disease has been shown to relate to higher ePP levels as well as lighter complexions.<sup>[51]</sup> The most serious consequence of EPP/XLPP lies in the hepatic dysfunction that occurs in approximately 5% of cases. and unfortunately, progresses to end-stage liver disease in 3-5% of patients.<sup>[9]</sup> Of note, higher levels of ePP and plasma PP levels increase the risk of PP hepatopathy. Such higher levels occur especially in XLPP (particularly males) to as does missense or nonsense mutations of both alleles of the gene.<sup>[51]</sup> FECH Genetic testing is recommended to verify the diagnosis as well as to help guide counseling for family members.

## 5. Summary and Conclusions

The porphyrias are a group of eight diseases, due mainly to inherited defects in genes and enzymes of normal heme biosynthesis. They present clinically in three different ways, as summarized above in the clinical vignettes presented: 1. Acute porphyrias--As acute attacks of severe pain, usually abdominal, in women aged 18-45 vears, often with tachycardia, systemic arterial hypertension, and passage of dark reddish to purple colored urine, which may become even darker after exposure to light air. especially at warm room and temperatures; 2. Porphyria cutanea tarda--As skin lesions especially on the backs of the hands and forearms, and sometimes also the neck, ears, and head (areas of chronic sun exposure), occurring mainly in middle-aged men who drink alcohol, have iron overload, and/or HCV infection; and 3. EPP/XLPP--As acute almost immediate photosensitivity, with itching, burning, and pain of skin following minutes of exposure to sunlight. Clinicians need to keep these diagnoses in mind and especially need to order the correct key tests to establish or to exclude the diagnosis of a porphyria. There are new treatments that are under study for these disorders, especially Givosiran for acute porphyrias and direct-acting antiviral drugs for PCT in the setting of HCV infection. There also is evidence that some patients with EPP/XLPP may respond favorably to iron replacement therapy. At our medical center and others of the Porphyrias Consortium of the USA, we are actively studying these newer treatments in organized clinical trials, and we welcome inquiries from physicians and other providers who may have subjects eligible for these studies. Please contact Dee Faust (delannin@wakehealth.edu; phone: 336-713-1441) or Herbert L. Bonkovsky, (hbonkovs@wakehealth.edu) for more information or to refer patients for these studies. Continuing research is the key to improving care for these patients.

Acknowledgements: This research was supported in part by the Porphyrias Consortium (U54 DK083909), which is a part of the NCATS Rare Diseases Clinical Research Network (RDCRN). RDCRN is an initiative of the Office of Rare Diseases Research (ORDR), NCATS, and is funded through a collaboration between NCATS and the NIDDK.

## References

- 1. Macalpine I, Hunter R. George III and the Mad Business. London: Allen Lane, 1969.
- 2. Sherman IW. Twelve Diseases that Changed Our World. Washington, DC: ASM Press, 2007.
- 3. Arnold WN. Vincent van Gogh: Chemicals, Crises, and Creativity. Berlin, Boston, Basel: Birkhauser, 1992.
- 4. Loftus LS, ArnoldWN. Vincent van Gogh's illness: Acute intermittent porphyria? BMJ 303: 1589-1591, 1991.
- Bonkovsky HL, Cable EE, Cable JW, Donohue SE, White EC, Greene YJ, Lambrecht RW, Srivastava KK, Arnold WN. Porphyrogenic properties of the terpenes camphor, pinene, and thujone (with a note on historic implications for absinthe and the illness of Vincent van Gogh). Biochem Pharmacol 43: 2359-2368, 1992.
- Waldenström J. Some observations on acute porphyria and other conditions with a change in the excretion of porphyrins. Acta Medica Scandinavica. 1934;83(1-4):281-316.
- 7. Bissell DM, Anderson KE, Bonkovsky HL. Porphyria. N Engl J Med. 2017: In press.
- 8. Stein JA, Tschudy DP. Acute intermittent porphyria. A clinical and biochemical study of 46 patients. Medicine (Baltimore). 1970;49(1):1-16.
- 9. Bonkovsky HL, Guo JT, Hou W, Li T, Narang T, Thapar M. Porphyrin and heme metabolism and the porphyrias. Compr Physiol. 2013;3[1]:365-401.
- 10. Innala E, Bäckström T, Bixo M, Andersson C. Evaluation of gonadotropin-releasing hormone agonist

treatment for prevention of menstrualrelated attacks in acute porphyria. Acta Obstet Gynecol Scand. 2010;89(1):95-100.

- Bonkovsky HL, Siao P, Roig Z, Hedleywhyte ET, Flotte TJ. Case records of the Massachusetts General Hospital. Case 20-2008. A 57-year-old woman with abdominal pain and weakness after gastric bypass surgery. N Engl J Med. 2008;358(26):2813-25.
- Bonkovsky HL, Maddukuri VC, Yazici C, et al. Acute porphyrias in the USA: features of 108 subjects from porphyrias consortium. Am J Med. 2014;127(12):1233-41.
- 13. Goldberg A. Acute intermittent porphyria. A study of 50 cases. <u>Q J</u> <u>Med.</u> 1959:28(110):183-209.
- 14. Waldenström J. The porphyrias as inborn errors of metabolism. Am J Med. 1957;22(5):758-73.
- 15. Cavanagh JB, Mellick RS. On the nature of the peripheral nerve lesions associated with acute intermittent porphyria. J Neurol Neurosurg Psychiatr. 1965;28:320-7.
- 16. Balwani M, Wang B, Anderson KE, et al. Acute Hepatic Porphyrias: Recommendations for Evaluation and Long Term Management. Hepatology. 2017: In press.
- 17. Magnussen C, Doherty J, Hess R, Tschudy D. Grand mal seizures and acute intermittent porphyria: the problem of differential diagnosis and treatment. Neurology. 1975;25(12):1121.
- 18. Anderson KE, Bloomer JR, Bonkovsky HL, et al. Recommendations for the diagnosis and treatment of the acute

porphyrias. Ann Intern Med. 2005;142(6):439-50.

- 19. Bylesjö I, Wikberg A, Andersson C. Clinical aspects of acute intermittent porphyria in northern Sweden: a population-based study. Scand J Clin Lab Invest. 2009;69(5):612-8.
- 20. Marsden JT, Chowdhury P, Wang J, et al. Acute intermittent porphyria and chronic renal failure. Clin Nephrol. 2008;69(5):339-46.
- 21. Pallet N, Mami I, Schmitt C, et al. High prevalence of and potential mechanisms for chronic kidney disease in patients with acute intermittent porphyria. Kidney Int. 2015;88(2):386-95.
- 22. Tchernitchko D, Tavernier Q, Lamoril J, et al. A Variant of Peptide Transporter 2 Predicts the Severity of Porphyria-Associated Kidney Disease. J Am Soc Nephrol. 2017;28(6):1924-1932.
- Goetsch CA, Bissell DM. Instability of hematin used in the treatment of acute hepatic porphyria. N Engl J Med. 1986;315(4):235-8.
- 24. Poh-fitzpatrick MB. A plasma porphyrin fluorescence marker for variegate porphyria. Arch Dermatol. 1980;116(5):543-7.
- 25. Andant C, Puy H, Bogard C, et al. Hepatocellular carcinoma in patients with acute hepatic porphyria: frequency of occurrence and related factors. J Hepatol. 2000;32(6):933-9.
- 26. Sardh E, Wahlin S, Bjornstedt M, Harper P, Andersson DE. High risk of primary liver cancer in a cohort of 179 patients with acute hepatic porphyria. J Inherit Metab Dis. 2013; 36(6):1063-1071.
- 27. D'avola D, López-franco E, Sangro B, et al. Phase I open label liver-directed gene therapy clinical trial for acute

intermittent porphyria. J Hepatol. 2016;65(4):776-83.

- 28. Biessen EA, Vietsch H, Rump ET, et al. Targeted delivery of oligodeoxynucleotides to parenchymal liver cells in vivo. Biochem J. 1999;340 ( Pt 3):783-92.
- 29. Chan A, Liebow A, Yasuda M, et al. Preclinical Development of a Subcutaneous ALAS1 RNAi Therapeutic for Treatment of Hepatic Porphyrias Using Circulating RNA Quantification. Mol Ther Nucleic Acids. 2015;4:e263.
- Soonawalla ZF, Orug T, Badminton MN, et al. Liver transplantation as a cure for acute intermittent porphyria. Lancet. 2004;363(9410):705-6.
- Waldenström J. Neurological symptoms caused by so-called acute porphyria. Acta Psychiatrica Scandinavica. 1939;14(1-2):375–379.
- 32. Sanders AR, Rincon-limas DE, Chakraborty R, et al. Association between genetic variation at the porphobilinogen deaminase gene and schizophrenia. Schizophr Res. 1993;8(3):211-21.
- 33. Cederlöf M, Bergen SE, Larsson H, Landén M, Lichtenstein P. Acute intermittent porphyria: comorbidity and shared familial risks with schizophrenia and bipolar disorder in Sweden. Br J Psychiatry. 2015;207(6):556-7.
- 34. Bonkovsky HL, Schady W. The neurological manifestations of acute porphyria. Semin Liver Dis. 1982;2: 108-124.
- 35. Jiménez-monreal AM, Murcia MA, Gómez-murcia V, et al. Anthropometric and Quality-of-Life Parameters in Acute Intermittent Porphyria Patients. Medicine (Baltimore). 2015;94(30):e1023.

- 36. Elder GH. The cutaneous porphyrias. Semin Dermatol. 1990;9(1):63-9.
- Badminton MN, Elder GH. Molecular mechanisms of dominant expression in porphyria. J Inherit Metab Dis. 2005;28(3):277-86.
- Lambrecht RW, Bonkovsky HL. Hemochromatosis and porphyria. Semin Gastrointest Dis. 2002;13: 109-119.
- 39. Cruz-rojo J, Fontanellas A, Moránjiménez MJ, et al. Precipitating/aggravating factors of porphyria cutanea tarda in Spanish patients. Cell Mol Biol (Noisy-le-grand). 2002;48(8):845-52.
- 40. Mukerji SK. Haem biosynthesis and human porphyria cutanea tarda: effects of alcohol intake. Indian J Exp Biol. 2000;38(7):635-42.
- 41. Daniell WE, Stockbridge HL, Labbe RF, et al. Environmental chemical exposures and disturbances of heme synthesis. Environ Health Perspect. 1997;105 Suppl 1:37-53.
- 42. Mor Z, Caspi E. Cutaneous complications of hormonal replacement therapy. Clin Dermatol. 1997;15(1):147-54.
- 43. Bonkovsky HL, Lambrecht RW, Shan Y. Iron as a co-morbid factor in nonhemochromatic liver disease. Alcohol. 2003;30: 137-144.
- 44. Sterling RK, Bralow S. Extrahepatic manifestations of hepatitis C virus. Curr Gatroenterol Rep. 206;8: 53-59.
- 45. Almehmi A, Deliri H, Szego GG, Teague AC, Pfister AK, Martin SA. Porphyria cutanea tarda in a patient with HIV-infection. W V Med J. 2005;101(1):19-21.
- 46. Shehan JM, Huerter CJ. Porphyria cutanea tarda associated with an acute

gastrointestinal bleed: The roles of supplemental iron and blood transfusion. Cutis. 2001;68: 147-150.

- 47. Lockwood WH, Poulos V, Rossi E, Curnow DH. Rapid procedure for fecal porphyrin assay. Clin Chem. 1985;31(7):1163-7.
- 48. Freesemann A, Frank M, Sieg I, Doss MO. Treatment of porphyria cutanea tarda by the effect of chloroquine on the liver. Skin Pharmacol. 1995;8(3):156-61.
- 49. Hift RJ, Corrigall AV, Hancock V, Kannemeyer J, Kirsch RE, Meissner PN. Porphyria cutanea tarda: the etiological importance of mutations in the HFE gene and viral infection is populationdependent. Cell Mol Biol (Noisy-legrand). 2002;48(8):853-9.
- 50. Armstrong DK, Sharpe PC, Chambers CR, Whatley SD, Roberts AG, Elder GH. Hepatoerythropoietic porphyria: a missense mutation in the UROD gene is associated with mild disease and an unusual porphyrin excretion pattern. Br J Dermatol. 2004;151(4):920-3.
- 51. Elder GH, Smith SG, Herrero C, et al. Hepatoerythropoietic porphyria: a new uroporphyrinogen decarboxylase defect or homozygous porphyria cutanea tarda?. Lancet. 1981;1(8226):916-9.
- 52. Balwani M, Naik H, Anderson KE, et al. Clinical, biochemical, and genetic characterization of North American patients with erythropoietic protoporphyria and X-linked protoporphyria. JAMA Dermatol. 2017: In press.
- Todd DJ. Erythropoietic protoporphyria. Br J Dermatol. Dec 1994;131[6]:751-766.
- 54. Balwani M, Bloomer J, Desnick R. Erythropoietic protoporphyria, autosomal recessive. In: Pagon RA,

Copyright 2017 KEI Journals. All Rights Reserved

Adam MP, Ardinger HH, et al., eds. Gene Reviews. Seattle [WA]1993.

- 55. Lecha M, Puy H, Deybach JC. Erythropoietic protoporphyria. Orphanet J Rare Dis. 2009;4:19.
- 56. Milligan A, Graham-brown RA, Sarkany I, Baker H. Erythropoietic protoporphyria exacerbated by oral iron therapy. Br J Dermatol. 1988;119(1):63-6.
- 57. Holme SA, Thomas CL, Whatley SD, Bentley DP, Anstey AV, Badminton MN. Symptomatic response of erythropoietic protoporphyria to iron supplementation. J Amer Acad Dermatol. 2007;56[6]:1070-1072.
- 58. Bentley DP, Meek EM. Clinical and biochemical improvement following low-dose intravenous iron therapy in a patient with erythropoietic protoporphyria. Br J Haematol. 2013;163[2]:289-291.
- 59. Barman-Aksözen J, Minder EI, Schubiger C, Biolcati G, Schneider-Yin X. In ferrochelatase-deficient protoporphyria patients, ALAS2 expression is enhanced and erythrocytic protoporphyrin concentration correlates with iron availability. Blood Cells, Molec, Dis. 2015;54[1]:71-77.
- 60. Bonkowsky HL, Bloomer JR, Ebert PS, Mahoney MJ. Heme synthetase deficiency in human protoporphyria. Demonstration of the defect in liver and cultured skin fibroblasts. J Clin Invest, 1975;56: 1139-1148.
- 61. Whitcombe DM, Carter NP, Albertson DG, Smith SJ, Rhodes DA, Cox TM. Assignment of the human ferrochelatase gene [FECH] and a locus for protoporphyria to chromosome 18q22. Genomics 1991;11[4]: 1152-1154.

- 62. Whatley SD, Ducamp S, Gouya L, et al. C-terminal deletions in the ALAS2 gene lead to gain of function and cause Xlinked dominant protoporphyria without anemia or iron overload. Am J Hum Genet. 2008;83[3]:408-414.
- 63. Bishop DF, Tchaikovskii V, Nazarenko I, Desnick RJ. Molecular expression and characterization of erythroid-specific 5aminolevulinate synthase gain-offunction mutations causing X-linked protoporphyria. Mol Med. 2013;19:18-25.
- 64. Elder GH, Gouya L, Whatley SD, Puy H, Badminton MN, Deybach JC. The molecular genetics of erythropoietic protoporphyria. Cell Mol Biol [Noisy-legrand]. 2009;55[2]:118-126.
- 65. Whatley SD, Mason NG, Holme SA, Anstey AV, Elder GH, Badminton MN. Molecular epidemiology of erythropoietic protoporphyria in the U.K. Br J Dermatol. 2010;162[3]:642-646.
- 66. Balwani M, Doheny D, Bishop DF, et al. Loss-of-function ferrochelatase and gainof-function erythroid-specific 5synthase aminolevulinate mutations causing erythropoietic protoporphyria and X-linked protoporphyria in North American patients reveal novel mutations and a high prevalence of Xlinked protoporphyria. Mol Med. 2013; 19:26-35.
- 67. Lane AM, McKay JT, Bonkovsky HL. Advances in the management of erythropoietic protoporphyria - role of afamelanotide. Appl Clin Genet. 2016; 9:179-189.
- 68. Mathews-Roth MM. The consequences of not diagnosing erythropoietic protoporphyria. Arch Dermatol 1980;116: 407.

- 69. Mathews-Roth MM, Pathak MA, Fitzpatrick TB, Harber LH, Kass EH. Beta carotene therapy for erythropoietic protoporphyria and other photosensitivity diseases. Arch Dermatol 1977; 113: 1229-1232.
- 70. Mathews-Roth MM, Rosner B. Longterm treatment of erythropoietic protoporphyria with cysteine. Photodermatol Photoimmunol Photomed 2002; 18: 307-309.
- 71. McCullough AJ, Barron D, Mullen KD, Petrelli M, Park MC, Mukhtar H, Bickers DR. Fecal protoporphyrin excretion in erythropoietic protoporphyria: Effect of cholestyramine and bile acid feeding. Gastroenterology 1988; 94: 177-181.
- 72. Gorchein A, Foster GR. Liver failure in protoporphyria: Long-term treatment with oral charcoal. Hepatology 1999; 29: 995-996.
- 73. Do KD, Banner BF, Katz E, Szymanski IO, Bonkovsky HL. Benefits of chronic plasmapheresis and intravenous hemealbumin in erythropoietic protoporphyria after orthotopic liver transplantation. Transplantation. 2002;73(3):469-72.
- 74. Reichheld JH, Katz E, Banner BF, Szymanski IO, Saltzman JR, Bonkovsky HL. The value of intravenous hemealbumin and plasmapheresis in reducing

postoperative complications of orthotopic liver transplantation for erythropoietic protoporphyria. Transplantation. 1999;67(6):922-8.

- 75. Rand EB, Bunin N, Cochran W, Ruchelli E, Olthoff KM, Bloomer JR. Sequential liver and bone marrow transplantation for treatment of erythropoietic protoporphyria. Pediatrics. 2006;118(6):e1896-9.
- 76. Wahlin S, Aschan J, Björnstedt M, Broomé U, Harper P. Curative bone marrow transplantation in erythropoietic protoporphyria after reversal of severe cholestasis. J Hepatol. 2007;46(1):174-9.
- 77. Harms J, Lautenschlager S, Minder CE, Minder EI. An alpha-melanocytestimulating hormone analogue in erythropoietic protoporphyria. N Engl J Med. 2009;360(3):306-7.
- 78. Harms JH, Lautenschlager S, Minder CE, Minder EI. Mitigating photosensitivity of erythropoietic protoporphyria patients by an agonistic analog of alpha-melanocyte stimulating hormone. Photochem Photobiol. 2009;85(6):1434-9.
- Langendonk JG, Balwani M, Anderson KE, et al. Afamelanotide for erythropoietic protoporphyria. N Engl J Med. Jul 2 2015;373[1]:48-59.