



Published: October 31, 2022

Citation: Ismail AY, Shaddox LM, et al., 2022. Peri-implantitis: A Review to Simplify a Mystifying Disease, Medical Research Archives, [online] 10(10). https://doi.org/10.18103/mra. v10i10.3201

Copyright: © 2022 European Society of Medicine. This is an open-access article distributed under the terms of the Creative Commons Attribution License, which permits unrestricted use, distribution, and reproduction in any medium, provided the original author and source are credited. DOI

<u>https://doi.org/10.18103/mra.</u> <u>v10i10.3201</u>

ISSN: 2375-1924

REVIEW ARTICLE

Peri-implantitis: A Review to Simplify a Mystifying Disease

Abdo Y Ismail, BDS¹; Luciana M. Shaddox, DDS, MS, PhD^{*1,2}; Mauro Pedrine Santamaria, DDS, MS, PhD^{1,2}; Mohanad Al Sabbagh, DDS, MS¹

¹Department of Oral Health Practice, Division of Periodontology, College of Dentistry, University of Kentucky, Lexington, Kentucky, USA

² Department of Oral Health Practice, Center for Oral Health Research, College of Dentistry, University of Kentucky, Lexington, Kentucky, USA

*<u>lshaddox@uky.edu</u>

ABSTRACT

Dental implants have been recently used as a long-term treatment modality for replacing missing teeth. However, dental implants have been associated with complications such as peri-implant mucositis and peri-implantitis. Therefore, the aim of this manuscript is to provide current information on the definition, etiology, diagnosis, and treatment options for peri-implant diseases.

Peri-implant mucositis is an inflammation of the mucosa surrounding the implant and if left untreated, It may progress to peri-impantitis, which is characterized by bone loss. Peri-implantitis is a pathologic inflammatory condition that is caused by plaque accumulation on the implant surface. Many risk factors have been linked with peri-implant disease; therefore, a multifactorial disease etiology is judicious. It complicates the disease diagnosis and management. Several treatment approaches have been implemented to decrease the bacterial load within the peri-implant tissue, decontaminate the implant surface, or regenerating the lost tissue around dental implant. Treatment can be broadly divided into: Surgical and non-surgical treatment. Non-surgical treatment has a limited efficacy due to the restricted access to the implant surface. Whereas, surgical or flap surgery seem to improve the clinical outcome for the treatment of periimplantitis either by utilizing a resective or regenerative approach. Patient compliance with supportive care and proper oral hygiene measures are of great importance to prevent the reformation of biofilm and calculus on teeth and implants and prevent both periodontitis and peri-implantitis. Preventive treatment is the best option to preclude advancement of peri-implant mucositis into periimplantitis and therefore, careful diagnosis of peri-implant diseases are essential for successful treatment outcomes.

Medical Research Archives

Peri-implantitis

Introduction:

Dental implants are considered to be a viable option for the long-term replacement of missing teeth ¹. However, dental implants are associated with different types of complications, biological complications are considered the most common. This includes, peri-implant mucositis, periimplantitis, soft tissue dehiscence, and marginal bone loss ². Peri-implantitis is a chronic inflammatory process that causes the breakdown of the tissues surrounding the implant ³. Clinical signs of peri-implant tissue inflammation, deep probing depth (PD), or bleeding on probing (BOP), along with progressive bone loss are typically observed

in implants affected by this disease ⁴.Tissue inflammation including redness, edema, and mucosal enlargement are common features seen in both peri-implant mucositis and periimplantitis. However, radiographic bone loss is the main factor that distinguishes peri-implantitis ⁵ (Figure 1). Previous studies reported that peri-implant mucositis precedes peri-implantitis. As a result, management of peri-implant mucositis is considered as a preventive measure for the preventing periimplantitis progression ^{4,6}. The aim of this review is to discuss the definition, etiology, diagnosis, and treatment options for peri-implant diseases.

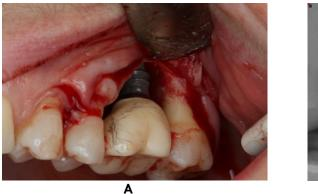

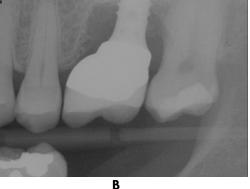

Figure 1:

- **a.** Clinical presentation of peri-implantitis showing a circumferential bony defect around dental implant at site #14
- b. Radiographic appearance of bone loss around dental implant

Prevalence, etiology and contributing Factors

The prevalence of peri-implantitis ranges between 2.7% and 47.1%. This varying range is due to plenty of etiologic factors and different disease definitions associated with the peri-implant disease ³. According to the consensus report by the 2017 workshop, a peri-implantitis case can be diagnosis by the presence of BOP, with or without suppuration on gentle probing, increased probina depth, and crestal bone loss. In the absence of previous records, diagnosis can be based on the presence of BOP or suppuration with gentle probing, PD of ≥ 6 mm, and bone loss of ≥ 3 mm⁷. The microbiology nature of peri-implantitis is mainly linked to the Gram-negative anerobic Porphyromonas gingivalis, microorganisms; Aggregatibacter actinomycetemcomitans, Prevotella intermedia, Treponema denticola, Bacterioides forsythus, Prevotella nigrescens, Fusobacterium nucleatum, and Peptostreptococcus micros ^{8,9}. Other predisposing risk factors involved in its etiology, such as history of pre-existing periodontal disease, further described below.

Peri-implant disease is a multifactorial condition, with the bacterial biofilm being the most common contributing factor ^{3,10}. Other predisposing risk factors are involved in the initiation of the periimplant disease. However, there is no consensus as to which factor is more significant in its etiology. These factors include, but are not limited to, poor oral hygiene, genetics, smoking, diabetes, width of keratinized tissue (KT), history of periodontal disease, implant malposition, restoration type, and residual cement ¹¹. In addition to the previous factors, history of

cardiovascular diseases, history of osteopenia/osteoporosis, flossing and brushing on implants, presence of an adjacent tooth, clinical signs of occlusal overloading, and presence of platform switching have been related to periimplant diseases either in a direct or an indirect manner ¹². According to Wilson et al 2009, one of the predisposing factors for delayed periimplantitis is extra-coronal residual cement. In this study he suggested that about 81% of the implants restored with cement-retained restorations that Medical Research Archives

have signs of peri-implantitis had residual cement ¹³. Another study supports the results of Wilson's study showing that the presence of extra-coronal residual cement in patients with a history of periodontal disease are more likely to develop peri-implantitis 11. Smokers also exhibit substantially more crestal bone loss than nonsmokers 14. Karoussis et al. (year) showed that development of peri-implantitis in smokers versus non- smokers was 18% vs 6% respectively ¹⁵. Additionally, for diabetic patients, there appears to be a 3-fold risk for peri-implantitis at the time of implant placement ¹⁶. Nevertheless, there is no conclusive evidence as to whether diabetes is a true risk factor/indicator for peri-implantitis ⁴. Previous systematic reviews also discussed the width of keratinized tissue (KT) as a factor that could affect peri-implant health, and it was indicated that a KT of <2 mm was associated with more plaque accumulation and soft tissue inflammation when compared with implants that were surrounded by a KT of ≥ 2 mm ^{17,18}. Though the evidence is still limited, there seems to be a plausible indication for the need to maintain ≥ 2 mm of keratinized tissue (KT) to ensure peri-implant health ¹⁹. A metaanalysis by Sgolastra et al 2013, revealed that periodontitis is a risk factor for implant loss. A significant risk for implant loss is also seen in patients with a history of periodontitis. Peri-implant bone loss was significantly higher in patients with active history of periodontal disease, when compared with periodontally healthy patients ²⁰.

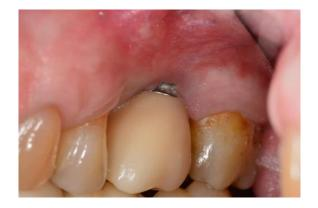

Figure 2: Dental implant at site #14 exhibits lack of keratinized around dental implant.

Onset and pattern of progression

According to the 7th European Workshop on Periodontology, the onset and progression of periimplantitis may be influenced by iatrogenic factors. These factors include, micro gap between the crown and the abutment, implant malpositioning, and over contouring of restorations ²¹. Implant position and crown design should enable easy access for oral hygiene for both self and professional cleaning. However, there are limited studies investigating the role of iatrogenic factors in developing peri-implant diseases 6. The pattern of peri-implant bone loss is non-linear, accelerating with progressive bone loss that increases with time ^{22,23}. A study by Derks et al 2016 showed that periimplantitis may occur early after implant placement. Fifty-two percent of the implants revealed early signs of bone loss (>0.5 mm) after the second year of placement, whereas 66% of implants showed bone loss after the third year in function ²³. The analysis suggested that peri-implantitis appears to progress faster when compared to periodontitis ^{24,25}. A systematic review by Chrcanovic et al 2014 showed that an increased risk for periodontal disease may increase the probability for implant failure, peri-implant bone loss, and postoperative infection ²⁶. Similar to periodontitis, peri-implantitis manifests with an identical cellular response with plasma cells lymphocytes and being the predominant cells. However, peri-implantitis exhibits a larger proportion of neutrophils, leukocytes and macrophages are present 27,28. It is also characterized by more dense vascular structures on the periphery of the cell infiltrate ²⁹.

Classification of peri-implant bone defects:

Monje et al 2019, classified the periimplant defects according to the morphology and severity of the bony defect ³⁰. (Table 1)

Medical Research Archives			Peri-implantitis	
Class	Α	В	C	
I (Infra-osseous)		U		
	Buccal Dehiscence	2/3 wall defect	Circumferential defect	
II (Horizontal) Supra- crestal/horizontal defect				
	Supra-crestal/horizontal defect			
III (Combined defect)				
	Buccal Dehiscence and horizontal bone loss	2/3 wall defect with horizontal bone loss	Circumferential defect with horizontal bone loss	

Table (1): Classification of peri-implant defect according to Monje et al 2019.

Severity of peri-implant disease:

According to Rosen et al, 2012, the periimplantitis severity was classified according to the probing depth and the amount of bone loss into 3 main categories: early, moderate and advanced ³¹.

	Early	Moderate	Severe
Probing depth (PD)	≥ 4mm	≥ 6mm	≥ 8mm
Bleeding/exudate	Bleeding and/or	Bleeding and/or	Bleeding and/or
	suppuration on probing.	suppuration on probing.	suppuration on probing.
Percentage of bone	$\leq 25\%$ of implant	25-50% of implant	≥ 50% of implant
loss	length	length.	length.

 Table (2): Classification of peri-implantitis severity according to Rosen et al 2012.

Implant risk assessment:

A study by Heitz-Mayfield et al 2020 introduced an implant disease risk assessment (IDRA) tool to estimate patients risks for developing peri-implantitis. This tool included has eight parameters that include: history of periodontitis, percentage of sites with BOP, number of teeth/implants with probing depths (PD) ≥ 5 mm, the ratio of periodontal bone loss (evaluated from a radiograph) divided by the patient's age, periodontitis disease stage and grade, compliance with supportive periodontal therapy, distance from the restorative margin to the marginal bone crest and prosthesis-related factors including prosthesis cleanability and fit. ³².

Parameter 1	Low risk	<u>Moderate risk</u>	<u>High risk</u>
Periodontal Disease History	No history	-	Positive History
Bleeding on Probing	≤10%	10-25%	≤10%
Presence of deep pockets	≤ 2 sites with ≥ 5 mm	3-6 sites with ≥5mm	6 sites with ≥5mm
Bone Loss relative to patient age	<0.5	0.5 to <1	≥1
Periodontitis Susceptibility	Stage 1 grade A	Stage 2 or 3, grade A or B	Stage 4 grade C
Compliance with Supportive Therapy	Compliant	≤ 5 months recalls interval of supportive periodontal therapy	≥ 6 months recalls interval of supportive periodontal therapy.
Distance from the bone to the restorative margin of the prosthesis	Tissue level implant	1.5mm	<1.5mm
Prosthesis fit	Well-fitting and cleansable screw- retained prosthesis or no excess cement (if cement retained)	Poorly fitting prosthesis with subgingival margin	Poor fit with subgingival margin and not cleansable prosthesis

Table (3): IDRA tool parameters and respective risk categories (adapted from Heitz-Mayfield et al. 2020)

Prevention and maintenance:

It has been shown that regular recall visits of implant supportive care is crucial for peri-implant health and stability ³². A previous study by Monje et al. 2016 revealed that peri-implant health was sustained when maintenance visits were completed within a period of five months or less ³³. The treatment of peri-implant mucositis is essential in preventing peri-implantitis as it always precedes peri-implantitis ³⁴. The long-term maintenance of implants is mainly based on routine and regimented dental visits. Patient compliance with six months or less maintenance visits is integral to the prevention of biological complications. It was shown that with compliant patients, bone fill of peri-implant defects after the treatment of peri-implant defect caused by peri-implantitis can be sustained for a longer period compared to non-compliant patients ³⁵. However, a cohort study by Mengel et al. 2007 reported that periodontally compromised patients lose their implants 2.3 times more often than those placed in patients with healthy periodontium ³⁶. Implant success depends mainly on the long-term maintenance of health around the peri-implant tissue. During maintenance visits, the patient's medical and dental history should be updated followed by reviewing oral hygiene measurements. In addition, a clinical and radiographic examination of the implant and surrounding tissue should be

completed to evaluate the implant stability and to eliminate plaque or calculus that could possibly be retained in the tissues surrounding the implant ³⁷.

Treatment:

The main goals of the treatment of periimplantitis lesions are to restore bone support and peri-implant tissue integration and reduce the softtissue inflammation in order to suppress disease progression. Implant surface decontamination is essential to attain such goal. Several treatment modalities have been recommended for the treatment of peri-implant infections. These treatments can be divided into non-surgical and surgical therapy. Surgical treatment can be either resective or regenerative surgery, depending on the anatomy of the bony defect and the periimplant mucosa condition ^{38,39}.

Non-surgical therapy:

Peri-implant debridement is one of the nonsurgical treatment therapies that is used to treat peri-implant infections. Such treatment will remove the causative factor, which is the adhered biofilm and hence, reduction of the bacterial load can be achieved. Furthermore, local, or systemic antibiotics, and antiseptics can be used as an adjunctive treatment. This adjunctive therapy has been recommended to enhance treatment outcomes ^{40,41}. Also, patient compliance and proper oral hygiene measures are of great importance to prevent the reformation of biofilm and calculus. ⁴². Different instruments can be used around implants, including materials that are not as rigid as titanium. The purpose of this is to avoid scratching and roughening the implant surface, which may result in more bacterial accumulation 43,44. Moreover, a study by Renvert et al 2006, revealed that the use of local antibiotics as an adjunct to debridement in early peri-implantitis resulted in less probing depths compared to debridement alone ⁴⁵. Different methodologies of mechanical debridement of implant surfaces have been evaluated for the treatment of peri-implantitis, with the main difference being that they are aimed more sub gingivally to decontaminate the exposed implant surfaces ⁴⁶. Abrasion with sodium bicarbonate has been used as a treatment approach for polishing and removing stains from natural teeth. Due to its high abrasiveness, it cannot be used around dental implants. Lately, a low abrasive amino-acid glycine powder has been introduced to effectively remove the biofilm from the root surfaces. It is exclusively useful for removing biofilm off the implant surfaces, without damaging the implant surface itself ⁴⁶. Another treatment modality for peri-implantitis is laser treatment. It has been shown to be a promising and predictable treatment approach. It allows the clinician to effectively ablate the tissue and detoxify the implant surface ⁴⁷⁻⁴⁹. In the non-surgical management of peri-implantitis, subgingival mechanical debridement is a necessity just like periodontitis. This reduces bleeding tendency to (20-50%) and results in pocket depth reduction. However non-surgical treatment of peri-implantitis has its limitations depending on the disease severity, in which case surgical intervention is necessary ³⁵. Currently, there are no clear clinical information that supports a single technique to treat periimplantitis, further studies are needed. 34

Surgical therapy:

Non-surgical therapy has a minor effect in treating majority of peri-implantitis cases due to limited access, therefore, surgical treatment is recommended in most of the cases ⁵⁰.

Surgical treatment of peri-implantitis should enhance the cleanability of the implant surface and obtain re-osseointegration ⁴². Several surgical approaches have been utilized for the treatment of peri-implantitis with overall great outcomes. These include open flap debridement, resective therapy, regenerative therapy, and combined therapy ⁵⁰. A previous case series by Leonhardt et al. has shown that open flap debridement successfully resolved the peri-implant infection in 58% of the cases ⁵¹. Resective surgery aims to reduce the peri-implant pockets by apically positioning the flap. It is mainly indicated when there is horizontal bone loss that led to exposure of the implant threads in non-esthetic areas ⁵². Implantoplasty or implant surface modification can positively affect the treatment outcomes when it is implemented as an adjunctive treatment with resective surgery ⁵³. This procedure is based on smoothing the rough implant surface creating a surface that is less prone to bacterial accumulation 54. Implant surface decontamination has been utilized with resective surgeries before debriding the implant. Surface contamination can be done by the use of chemical, biological and antibacterial agents such as chlorhexidine gluconate (CHX), sterile saline, and hydrogen peroxide (H202), antibiotics, or laser therapy ⁵⁰. A factor that may complicate decontamination is the geometry of the implant threads. Rough implant surfaces are more susceptible to bacterial colonization ⁵⁵. Another treatment modality is regenerative surgery. Bone augmentation has been used to regenerate the bony defect that is caused by peri-implant disease, to re-establish the structural and functional connection between the bone and implant, and to stop the soft tissue recession ⁵⁶. Peri-implant defects can be augmented by using autogenous, allogenic, xenogeneic, or alloplastic bone grafts ⁵⁰. Although historically autogenous bone grafting has been considered the gold standard. More recent research has demonstrated that xenograft materials have a superior clinical and radiographic outcome over autogenous bone grafts 57. Both resective and regenerative approaches can be implemented together in cases of combined bony defects. There is inconclusive evidence to support regenerative treatment approach over resective treatment ⁵⁰. However, these techniques do not treat the disease but rather fill the osseous defect to prevent disease progression ⁵⁸. Therefore, further long-term studies in humans involving sufficient numbers of subjects are needed to provide a solid basis for recommendations regarding the surgical treatment of peri-implantitis 59.

Conclusions:

- Biological complications around implants, such as mucositis and peri-implantitis are very prevalent.
- Several factors have been linked with periimplant disease; therefore, a multifactorial disease etiology is judicious. It complicates the disease diagnosis and management ⁶⁰.

- The treatment of peri-implant mucositis is essential in preventing peri-implantitis as it always precedes peri-implantitis³⁴.
- Treatment approach of peri-implant disease should be based on disease type and severity and defect morphology ⁵⁰.
- Screw-retained restorations of dental implant is preferred option whenever possible, given the association of excess cement and peri-implantitis ¹¹.
- Patient compliance with supportive care and proper oral hygiene measures are of great importance to prevent the reformation of biofilm and calculus on teeth and implants and prevent both periodontitis and peri-implantitis

Author's recommendations:

- Non-surgical treatment of peri-implant disease can be initiated. If the condition did not improve, surgical intervention is implemented.
- Open flap debridement will provide better access to the implant surface and therefore, more favorable outcome compared to nonsurgical treatment is expected, therefore, more favorable outcome compared to non-surgical treatment.
- Implant surface decontamination can be performed mechanically with friction of a sterile gaze/cotton ball wetted in an adjunct agent.

Hydrogen peroxide, Chlorhexidine or saline can be performed.

- Laser treatment can also be used for implant surface decontamination.
- The adjunct use of local or systemic antibiotic may have an additional benefit in the resolution of infection around dental implant
- Resective surgery can be used in periimplantitis cases with horizontal bone loss to reduce the pocket around dental implant. This can be achieved with apically flap positioning that could include osseous removal or not.
- Regenerative therapy is the treatment of choice in contained bony defect.

Conflict of interest:

The authors declare no conflicts of interest related to this case report.

All authors have made substantial contributions to the manuscript and revised it critically and have given final approval of the version to be published.

Funding statement:

The authors did not receive support from any organization for the submitted work.

Acknowledgement:

The authors have no conflict of interest regarding this review.

References:

- 1. Klinge B, Meyle J, 2 WG. Peri-implant tissue destruction. The third EAO consensus conference 2012. Clinical Oral Implants Research. 2012;23:108-110.
- Berglundh T, Persson L, Klinge B. A systematic review of the incidence of biological and technical complications in implant dentistry reported in prospective longitudinal studies of at least 5 years. Journal of clinical periodontology. 2002;29:197-212.
- Monje A, Galindo-Moreno P, Tözürm TF, Suárez-López del Amo F, Wang H-L. Into the paradigm of local factors as contributors for peri-implant disease. International Journal of Oral & Maxillofacial Implants. 2016;31(2).
- 4. Schwarz F, Derks J, Monje A, Wang HL. Peri-implantitis. Journal of clinical periodontology. 2018;45:S246-S266.
- Lindhe J, Meyle J, Periodontology GDotEWo. Peri-implant diseases: consensus report of the sixth European workshop on periodontology. Journal of clinical periodontology. 2008;35:282-285.
- Jepsen S, Berglundh T, Genco R, et al. Primary prevention of peri-implantitis: Managing peri-implant mucositis. Journal of clinical periodontology. 2015;42:S152-S157.
- Berglundh T, Armitage G, Araujo MG, et al. Peri-implant diseases and conditions: Consensus report of workgroup 4 of the 2017 World Workshop on the Classification of Periodontal and Peri-Implant Diseases and Conditions. Journal of periodontology. 2018;89:S313-S318.
- van der Reijden W, Vissink A, Raghoebar G, Stegenga B. Microbiota around rootformed endosseous implants. A review of the literature. Int J Oral Maxillofac Implants. 2002;17:829-838.
- Shibli JA, Martins MC, Lotufo RFM, Marcantonio Jr E. Microbiologic and radiographic analysis of ligature-induced peri-implantitis with different dental implant surfaces. International Journal of Oral & Maxillofacial Implants. 2003;18(3).
- 10. Heitz-Mayfield L, Lang NP. Comparative biology of chronic and aggressive periodontitis vs. peri-implantitis. Periodontology 2000. 2010;53:167-181.
- Linkevicius T, Puisys A, Vindasiute E, Linkeviciene L, Apse P. Does residual

cement around implant-supported restorations cause peri-implant disease? A retrospective case analysis. *Clinical oral implants* research. 2013;24(11):1179-1184.

- Romandini M, Lima C, Pedrinaci I, Araoz A, Soldini MC, Sanz M. Prevalence and risk/protective indicators of peri-implant diseases: A university-representative crosssectional study. Clinical Oral Implants Research. 2021;32(1):112-122.
- Wilson Jr TG. The positive relationship between excess cement and peri-implant disease: a prospective clinical endoscopic study. Journal of periodontology. 2009;80(9):1388-1392.
- Lindquist L, Carlsson G, Jemt T. A prospective 15-year follow-up study of mandibular fixed prostheses supported by osseointegrated implants. Clinical results and marginal bone loss. Clinical oral implants research. 1996;7(4):329-336.
- 15. Karoussis IK, Salvi GE, Heitz-Mayfield LJ, Brägger U, Hämmerle CH, Lang NP. Longterm implant prognosis in patients with and without a history of chronic periodontitis: a 10-year prospective cohort study of the ITI® Dental Implant System. Clinical oral implants research. 2003;14(3):329-339.
- Daubert DM, Weinstein BF, Bordin S, Leroux BG, Flemmig TF. Prevalence and predictive factors for peri-implant disease and implant failure: a cross-sectional analysis. Journal of periodontology. 2015;86(3):337-347.
- Lin GH, Chan HL, Wang HL. The significance of keratinized mucosa on implant health: a systematic review. Journal of periodontology. 2013;84(12):1755-1767.
- Brito C, Tenenbaum HC, Wong BK, Schmitt C, Nogueira-Filho G. Is keratinized mucosa indispensable to maintain peri-implant health? A systematic review of the literature. Journal of Biomedical Materials Research Part B: Applied Biomaterials. 2014;102(3):643-650.
- Gobbato L, Avila-Ortiz G, Sohrabi K, Wang C-W, Karimbux N. The effect of keratinized mucosa width on peri-implant health: a systematic review. International Journal of Oral & Maxillofacial Implants. 2013;28(6).

- Sgolastra F, Petrucci A, Severino M, Gatto R, Monaco A. Periodontitis, implant loss and peri-implantitis. A meta-analysis. *Clinical* oral implants research. 2015;26(4):e8-e16.
- 21. Lang NP, Berglundh T, Periodontology WGotSEWo. Periimplant diseases: where are we now?–Consensus of the Seventh European Workshop on Periodontology. Journal of clinical periodontology. 2011;38:178-181.
- 22. Fransson C, Tomasi C, Pikner SS, et al. Severity and pattern of peri-implantitisassociated bone loss. Journal of clinical periodontology. 2010;37(5):442-448.
- 23. Derks J, Schaller D, Håkansson J, Wennström JL, Tomasi C, Berglundh T. Periimplantitis–onset and pattern of progression. Journal of clinical periodontology. 2016;43(4):383-388.
- 24. Axelsson P, Lindhe J. Effect of controlled oral hygiene procedures on caries and periodontal disease in adults. *Journal of clinical periodontology*. 1978;5(2):133-151.
- Schätzle M, Löe H, Bürgin W, Ånerud Å, Boysen H, Lang NP. Clinical course of chronic periodontitis: I. Role of gingivitis. Journal of clinical periodontology. 2003;30(10):887-901.
- Chrcanovic BR, Albrektsson T, Wennerberg A. Periodontally compromised vs. periodontally healthy patients and dental implants: a systematic review and metaanalysis. Journal of dentistry. 2014;42(12):1509-1527.
- 27. Berglundh T, Zitzmann NU, Donati M. Are peri-implantitis lesions different from periodontitis lesions? *Journal of clinical periodontology*. 2011;38:188-202.
- Berglundh T, Gislason Ö, Lekholm U, Sennerby L, Lindhe J. Histopathological observations of human periimplantitis lesions. Journal of clinical periodontology. 2004;31(5):341-347.
- 29. Carcuac O, Berglundh T. Composition of human peri-implantitis and periodontitis lesions. Journal of dental research. 2014;93(11):1083-1088.
- Monje A, Pons R, Insua A, Nart J, Wang HL, Schwarz F. Morphology and severity of peri-implantitis bone defects. Clinical Implant Dentistry and Related Research. 2019;21(4):635-643.
- 31. Froum SJ, Rosen PS. A proposed classification for peri-implantitis.

International journal of periodontics and restorative dentistry. 2012;32(5):533.

- 32. Heitz-Mayfield LJ, Heitz F, Lang NP. Implant Disease Risk Assessment IDRA-a tool for preventing peri-implant disease. Clinical oral implants research. 2020;31(4):397-403.
- 33. Monje A, Aranda L, Diaz K, et al. Impact of maintenance therapy for the prevention of peri-implant diseases: a systematic review and meta-analysis. *Journal of dental* research. 2016;95(4):372-379.
- 34. Graziani F, Figuero E, Herrera D. Systematic review of quality of reporting, outcome measurements and methods to study efficacy of preventive and therapeutic approaches to peri-implant diseases. Journal of clinical periodontology. 2012;39:224-244.
- 35. Renvert S, Hirooka H, Polyzois I, Kelekis-Cholakis A, Wang HL, 3 WG. Diagnosis and non-surgical treatment of peri-implant diseases and maintenance care of patients with dental implants–Consensus report of working group 3. International dental journal. 2019;69:12-17.
- 36. Mengel R, Behle M, Flores-de-Jacoby L. Osseointegrated implants in subjects treated for generalized aggressive periodontitis: 10-year results of a prospective, long-term cohort study. Journal of periodontology. 2007;78(12):2229-2237.
- Gulati M, Govila V, Anand V, Anand B. Implant maintenance: a clinical update. International scholarly research notices. 2014;2014.
- Romeo E, Ghisolfi M, Murgolo N, Chiapasco M, Lops D, Vogel G. Therapy of periimplantitis with resective surgery: A 3-year clinical trial on rough screw-shaped oral implants. Part I: clinical outcome. Clinical oral implants research. 2005;16(1):9-18.
- Roccuzzo M, Bonino F, Bonino L, Dalmasso P. Surgical therapy of peri-implantitis lesions by means of a bovine-derived xenograft: Comparative results of a prospective study on two different implant surfaces. Journal of clinical periodontology. 2011;38(8):738-745.
- 40. Heitz-Mayfield LJ, Lang NP. Antimicrobial treatment of peri-implant diseases. International Journal of Oral & Maxillofacial Implants. 2004;19(7).

- 41. Mombelli A, Lang N. Antimicrobial treatment of peri-implant infections. *Clinical* oral implants research. 1992;3(4):162-168.
- 42. Figuero E, Graziani F, Sanz I, Herrera D, Sanz M. Management of peri-implant mucositis and peri-implantitis. Periodontology 2000. 2014;66(1):255-273.
- 43. Augthun M, Tinschert J, Huber A. In vitro studies on the effect of cleaning methods on different implant surfaces. *Journal of periodontology*. 1998;69(8):857-864.
- 44. Fox SC, Moriarty JD, Kusy RP. The effects of scaling a titanium implant surface with metal and plastic instruments: an in vitro study. Journal of periodontology. 1990;61(8):485-490.
- 45. Renvert S, Lessem J, Dahlén G, Lindahl C, Svensson Μ. Topical minocycline microspheres versus topical chlorhexidine gel as an adjunct to mechanical peri-implant debridement of incipient infections: a randomized clinical trial. Journal of clinical periodontology. 2006;33(5):362-369.
- Smeets R, Henningsen A, Jung O, Heiland M, Hammächer C, Stein JM. Definition, etiology, prevention and treatment of periimplantitis–a review. Head & face medicine. 2014;10(1):1-13.
- Deppe H, Horch H-H, Henke J, Donath K. Peri-implant care of ailing implants with the carbon dioxide laser. International Journal of Oral & Maxillofacial Implants. 2001;16(5).
- 48. Sculean A, Schwarz F, Becker J. Antiinfective therapy with an Er: YAG laser: influence on peri-implant healing. *Expert Review of Medical Devices*. 2005;2(3):267-276.
- Kotsakis GA, Konstantinidis I, Karoussis IK, Ma X, Chu H. Systematic review and metaanalysis of the effect of various laser wavelengths in the treatment of periimplantitis. Journal of periodontology. 2014;85(9):1203-1213.
- 50. Schwarz F, Jepsen S, Obreja K, Galarraga-Vinueza ME, Ramanauskaite A. Surgical therapy of peri-implantitis.

Periodontology 2000. 2022;88(1):145-181.

- 51. Leonhardt Å, Dahlén G, Renvert S. Fiveyear clinical, microbiological, and radiological outcome following treatment of peri-implantitis in man. *Journal of periodontology*. 2003;74(10):1415-1422.
- 52. Khoury F, Keeve PL, Ramanauskaite A, et al. Surgical treatment of peri-implantitis— Consensus report of working group 4. International dental journal. 2019;69:18-22.
- 53. Renvert S, Polyzois I, Claffey N. Surgical therapy for the control of peri-implantitis. *Clinical oral implants research*. 2012;23:84-94.
- 54. Romeo E, Lops D, Chiapasco M, Ghisolfi M, Vogel G. Therapy of peri-implantitis with resective surgery. A 3-year clinical trial on rough screw-shaped oral implants. Part II: radiographic outcome. Clinical oral implants research. 2007;18(2):179-187.
- 55. Renvert S, Polyzois I, Claffey N. How do implant surface characteristics influence peri-implant disease? Journal of clinical periodontology. 2011;38:214-222.
- 56. Jepsen S, Schwarz F, Cordaro L, et al. Regeneration of alveolar ridge defects. Consensus report of group 4 of the 15th European Workshop on Periodontology on Bone Regeneration. Journal of Clinical Periodontology. 2019;46:277-286.
- 57. Roos-Jansåker AM, Renvert H, Lindahl C, Renvert S. Submerged healing following surgical treatment of peri-implantitis: a case series. Journal of Clinical Periodontology. 2007;34(8):723-727.
- Claffey N, Clarke E, Polyzois I, Renvert S. Surgical treatment of peri-implantitis. Journal of clinical periodontology. 2008;35:316-332.
- 59. Schou S, Berglundh T, Lang NP. Surgical treatment of peri-implantitis. International Journal of Oral & Maxillofacial Implants. 2004;19(7).
- 60. Dixon DR, London RM. Restorative design and associated risks for peri-implant diseases. *Periodontology* 2000. 2019;81(1):167-178.