Medical Research Archives, Volume 4, Issue 6.

Primary Non-Hodgkin's Lymphoma of the Cervix: A Case Report

Authors:

Keisha Brooks, MS, CT(ASCP)MB Assistant Professor University of Tennessee Health Science Center Department of Clinical Laboratory Sciences Memphis, TN

David W. Mensi, BS, SCT(ASCP) Trumbull Laboratory Memphis, TN dmensi@comcast.net

Thomas Wesley Williamson, MS, MT(ASCP) Assistant Professor University of Tennessee Health Science Center Department of Clinical Laboratory Sciences Memphis, TN

Corresponding Author:

Keisha Brooks 930 Madison Avenue Suite 678 Memphis, TN 38163

E-mail: <u>kbrook13@uthsc.edu</u> Work Number: 901-448-2718 Fax Number: 901-448-7545

Conflict of Interest Statement:

We certify that there is no conflict of interest with any commercial entities or other associations regarding the material discussed in this case report.

Abstract

Primary non-Hodgkin's lymphoma is extremely rare in the uterine cervix with approximately 150 cases reported to date. We report a case of primary non-Hodgkin's lymphoma of the cervix. A 48-year-old woman presented with vaginal bleeding and rapid weight loss along with a cervical mass upon pelvic examination. A Pap test and cervical biopsy was performed. The Pap test showed malignant cells morphologically consisted with lymphoma. Cervical biopsy and immunohistochemical studies confirmed the diagnosis of diffuse large B cell lymphoma (DLBCL), germinal center type. The similarities of this disease to common cancers of the uterine cervix can pose a diagnostic challenge both clinically and cytologically. Histologic and immunohistochemical studies are necessary to confirm a diagnosis of primary non-Hodgkin's lymphoma of the cervix.

Key Words: primary non-Hodgkin's lymphoma; diffuse large B cell lymphoma; DBCL

Introduction

Primary non-Hodgkin's lymphoma is a rare disease that accounts for less than 1% of extranodal lymphomas arising from the uterine cervix. As of 2006 approximately 150 cases of the disease have been reported. Clinical symptoms include abnormal bleeding and enlarged cervix upon pelvic examination. Primary non-Hodgkin's lymphoma of the female genital tract can clinically mimic primary carcinoma of the cervix. We report a case of primary non-Hodgkin's lymphoma located in the uterine cervix and describe the Pap test and cervical biopsy findings.

Case Report

A 48-year-old woman presented with vaginal bleeding every day for a period of several weeks along with a 25 lb weight loss over a two month period. Upon pelvic examination a 14 cm cervical mass was noted. A ThinPrep Pap test along with a cervical biopsy was performed by the gynecologist. The cervical biopsy sample consisted of a 1.5x0.8x0.1 cm aggregate of irregular, hemorrhagic soft tissue fragments and mucus. The patient did not have a history of lymphoma. After the diagnosis of lymphoma the patient was sent to a different physician for treatment.

Findings

The Pap test revealed a background of blood and Numerous single-lying tumor diathesis. abnormal cells were present that were large and monotonous in size with scant cytoplasm. Most nuclei were lobulated with irregular granular chromatin. Many nuclei possessed multiple prominent nucleoli. The cytologic diagnosis was malignant tumor cells consistent with lymphoma. The cervical biopsy revealed a cell pattern identical to that observed on cytology. A diffuse pattern of malignant lymphocytes with a mixture of large cleaved and noncleaved cells was present with lobulated and irregular nuclear

membranes and occasional nucleoli. Initial immunohistochemical analysis showed diffusely positive staining for CD20, while staining for cytokeratin was negative. Additional immunohistochemical stains were performed to further classify the lymphoma. The large neoplastic B cells were positive for CD10 and BCL6. They were negative for MUM1, cyclin D1, CD3 and CD5. CD3 and CD5 highlighted small background T cells. The final pathologic diagnosis was diffuse large B cell lymphoma (DLBCL), germinal center type.

Discussion

Primary non-Hodgkin's lymphoma of the uterine cervix is extremely rare. There is a wide age range of this disease, from 20-80 years with a median age in the early 40's.6 The rare occurrence of this disease presents a diagnostic challenge for the clinician and pathologist. Most patients present with abnormal uterine bleeding and a cervical mass or lesion.^{3,4,5} Because abnormal uterine bleeding is a common symptom of cancer in the uterine cervix, many cases have been reported as a primary tumor of endometrial or cervical origin. Durson et al.6 reported other symptoms include pelvic pain, post coital bleeding, and postmenopausal bleeding. Typical symptoms of lymphomas such as night sweats, fever, and weight loss have been occurrences in primary lymphomas. 4,5,7 Harris and Scully⁸ reported that 67% of tumors reveal a subepithelial mass without a visible ulcerated lesion or abnormal epithelium. Because the disease typically does not arise in cervical mucosa, cytology is not a reliable screening tool. In most cases patients present with negative Pap cytology, and malignant lymphocytes are not exfoliated unless a lesion is present.9 Differential cytologic diagnoses of primary non-Hodgkin's lymphoma include chronic inflammation, poorly

Medical Research Archives, Volume 4, Issue 6.

Primary Non-Hodgkin's Lymphoma of the Cervix: A Case Report

differentiated cervical carcinoma, and sarcoma.^{3,10}

Histologic and immunohistochemical or molecular analyses must be performed to confirm a diagnosis of lymphoma. In order to be considered a primary lymphoma of the cervix, the tumor must meet three criteria: 1) be confined to the cervix, 2) no evidence of lymphoma elsewhere for at least several months, and no evidence of leukemia.11The most common histologic type of primary cervical lymphoma is diffuse large B cell lymphoma.¹⁰ This case showed the patient had a diffuse large B cell lymphoma, germinal center type. Large neoplastic B cell lymphomas show a positive staining reaction to CD10 and BCL6, and a negative staining reaction for MUM1, CD3, and CD5. Germinal center subtype (CD10+, BCL6+, MUM1-) lymphomas have superior treatment outcomes compared to non-germinal center subtype (CD10-, BCL6-. MUM1+)lymphomas.12

It is important that a correct diagnosis of this rare disease is made due to the differences in treating primary cervical lymphoma and common cancers of the cervix.

The most common first treatment or large diffuse B-cell lymphoma is combined rituximab and CHOP (cyclophosphamide, doxorubicin, vincristine, and prednisone) chemotherapy ^{13,14}. Several studies have reported localized treatment with radio therapy and surgery along with rituximab and CHOP improve the overall outcome of patients and is considered to be the favored course of treatment among many clinicians ^{14,15,16}. When compared to nodal lymphomas, extranodal lymphomas typically have a poorer prognosis due to challenges in diagnostic accuracy of the disease.

However, Pham et al⁷ reported that patients who are diagnosed in the early stage of the disease have a better prognosis that is comparable to other cancers of the uterine cervix.

In summary, primary non-Hodgkin's lymphoma of the uterine cervix is extremely rare. Cytology alone is not a reliable method for an accurate diagnosis of the disease. Histopathologic analysis along with immunohistochemical stains are needed to confirm a diagnosis of primary cervical lymphoma. Combination chemotherapy with either surgery or radiation therapy is the most frequent published recommendation of treatment for the disease.

References

- 1. Dang HT, Terk MR, Colleti PM, Shalaerth JB, Curtin JP. Primary lymphoma of the cervix: MRI findings with gadolinium. Magn Reson Imaging 1991;9:941-944. Available from http://www.ncbi.nlm.nih.gov/entrez/query.fcgi?cmd=Retrieve&db=PubMed&dopt=Citation&list_uids=1766319. Accessed on July 18, 2014.
- 2. Frey, NV, Svoboda J, Andreas C, Tsai DE, et al. Primary lymphoma of the cervix and uterus: The University of Pennsylvania's experience and a review of the literature. Leuk and Lymph 47;1894-1901.
- 3. Chan JK, Loizzi V, Magistris A, et al. Clinicopathologic features of six cases of primary cervical lymphoma. Am Journ Obstet Gynecol 2005;193: 866-872.
- 4. Trehaile TR, killackey MA. Primary pelvic non-Hodgkin's lymphoma. Obstet Gynecol; 97:717-720.
- 5. Perren T, Farrant M, McCarthy K, Harper P, Wiltshaw E. Lymphomas of the cervix and upper vagina: A report of five cases and a review of the literature. Gynecol Oncol 1992; 44(1): 87-95.
- 6. Dursun P, Gultekin M, Bogdaz G,et al. Primary cervical lymphoma: Report of two cases and review of the literature. Gynecol Oncol 2005;98:484-489.
- 7. Pham Dc, Guthrie TH, Ndubisi B. HIV-associated primary cervical non-Hodgkin's lymphoma and two other cases of primary pelvic non-Hodgkin's lymphoma. Gynecol Oncol 2003;90:204-206.
- 8. Harris NL, Scully RE. Malignant lymphoma and granulocytic sarcoma of the uterus and vagina: A

- clinicopathologic analysis of 27 cases. Cancer 1984; 53:2530-2545.
- 9. Muntz HG, Ferry JA, Flynn D, Fuller AF, Tarrazo HM. Stage IE primary malignant lymphomas of the uterine cervix. Cancer 1991; 68: 2023-2032.
- 10. Vang R, Mederios LJ, Ha CS, Deavers M. Non-Hodgkin's lymphoma involving the uterus: A clinicopathologic analysis of 26 cases. Mod Pathol 2000;13:19-28.
- 11. Yamamoto Y, Chaki O, Nakayama M. Two cases of non-Hodgkin's lymphoma involving the uterus. Gynecol Obstst 2014;4:1-3.
- 12. Nyman H, Adde, M, et al. Prognostic impact of immunohistochemically defined germinal center phenotype in diffuse large B-cell lymphoma patients treated with immunochemotherapy. Blood 2007; 109(11): 4930-4935.
- 13. Perren T, Farrant M, et al. Lymphomas of the cervix and upper vagina: A report of five cases and a review of the literature. Gynecol Oncol 1992;44;87-95.
- 14. Stroh EL, Besa PC, et al. Treatment of patients with lymphomas of the uterus and cervix with combination chemotherapy and radiation therapy. Cancer 1995;75: 2392-2399.
- 15. Korcum AF, Karadogan I, Aksu G, et al. Primary follicular lymphoma of the cervix uteri: A review. Ann Hematol 2007;86: 623-630.
- 16. Miller TP, Dahlberg S, Cassady JR, Adelstein DJ, et al. Chemotherapy alone compared with chemotherapy plus radiotherapy for localized intermediate and high grade non-Hodgkin's lymphoma. N Engl J Med 1998; 339:21-26.

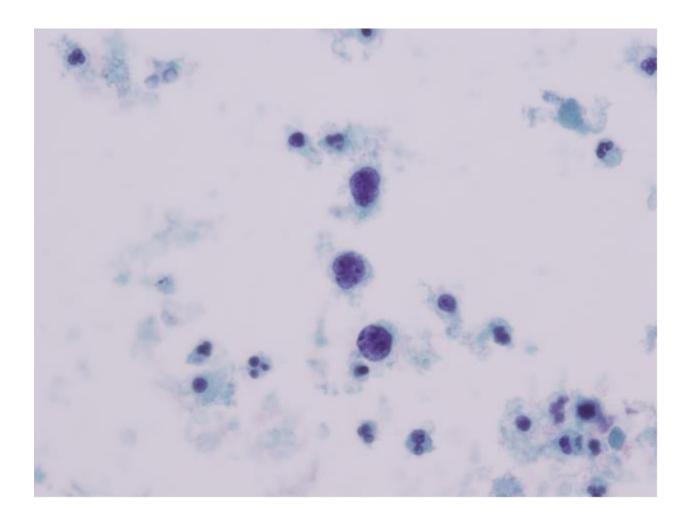

Figure 1: ThinPrep Pap Test

Single-lying malignant lymphocytes with irregular, lobulated nuclear membranes are present. The nuclei possess multiple nucleoli. Diathesis can be seen in the background. (Papanicolaou stain, X400)

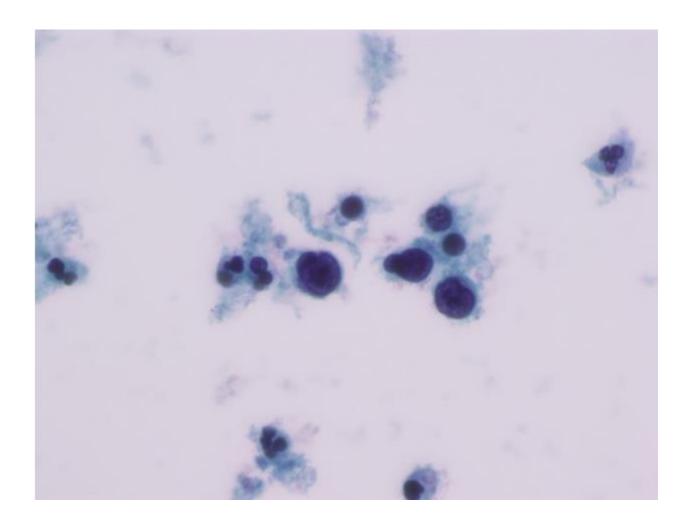

Figure 2: ThinPrep Pap Test

Single-lying malignant lymphocytes are 2-3X the size of normal lymphocytes and possess irregular nuclear membranes as opposed to the smooth nuclear membranes of normal lymphocytes. (Papanicolaou stain, X600)

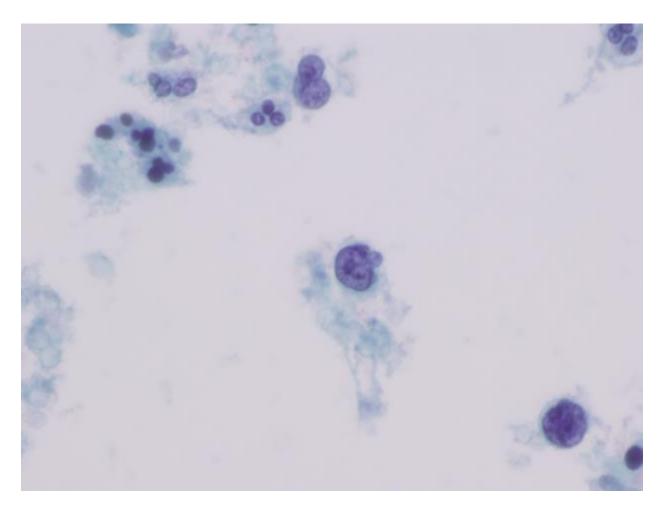

Figure 3: ThinPrep Pap Test

Several single-lying malignant lymphocytes, one with a prominent Koss's nose (center). (Papanicolaou stain, X600)

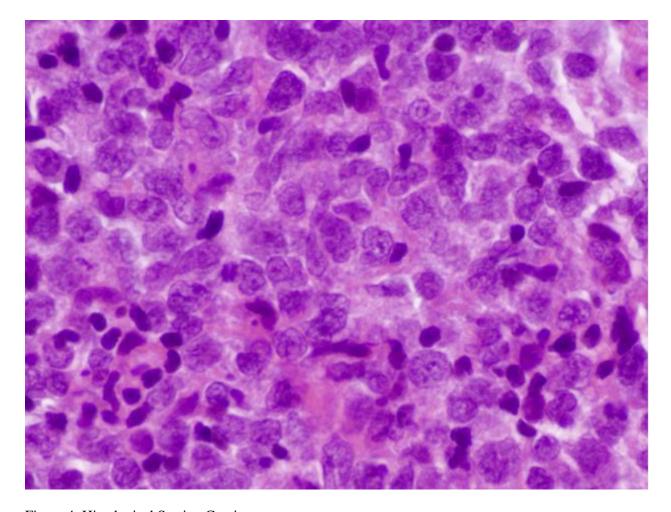

Figure 4: Histological Section Cervix

Sheets of large neoplastic lymphoid cells many with irregular, lobulated nuclear membranes. (H & E, X600)

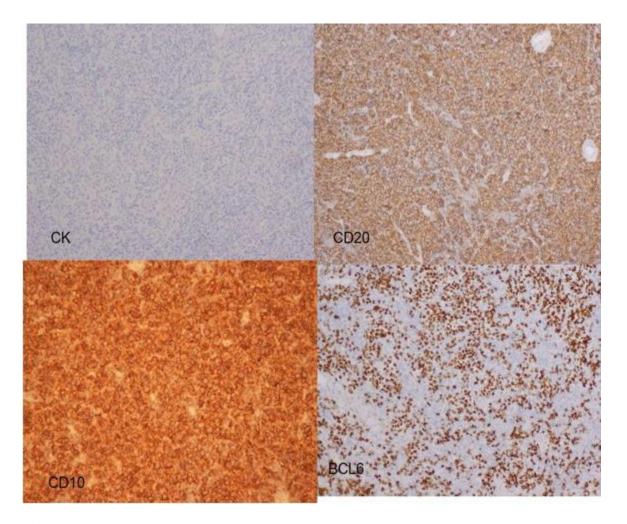

Figure 5:

CK Stain: Negative (rules out an epithelial cancer) CD20 Stain: Positive

CD20 Stain: Positive CD10 Stain: Positive BCL 6 Stain: Positive